Association Of Root Canal Treated Teeth And Tooth Fracture

Turkish Online Journal of Qualitative Inquiry (TOJQI) Volume 12, Issue 5, June 2021: 1696- 1703

Association Of Root Canal Treated Teeth And Tooth Fracture

Hemashree J

Saveetha Dental College & Hospitals Saveetha Institute of Medical and Technical Sciences Saveetha University, Chennai , India Email ID: <u>151501063.sdc@saveetha.com</u>

Iffat Nasim

Professor Department of Conservative Dentistry and Endodontics, Saveetha Dental College & Hospitals Saveetha Institute of Medical and Technical Sciences Saveetha University, Chennai, India. Email ID: <u>iffatnasim@saveetha.com</u>

Manjari Chaudhary

Senior Lecturer Department of Oral Medicine and Radiology, Saveetha Dental College & Hospitals Saveetha Institute of Medical and Technical Sciences Saveetha University, Chennai, India Email ID: <u>manjaric.sdc@saveetha.com</u>

ABSTRACT

Tooth fracture especially the vertical root fractures are more commonly associated with endodontically treated teeth. A tooth diagnosed for vertical fracture can be restored to function and not always have to be extracted. The aim of the study was to find the association of root canal treated teeth and tooth fractures and to compare them with non-root canal treated teeth and tooth fractures. This retrospective study included 86, 000 subjects who reported to the Dental Hospital during June 2019- March 2020 among which 147 subjects were recruited for the study who met the inclusion criteria. It was noted that tooth fracture was associated with root canal treated (53.7%) compared to non-root canal treated teeth (46.3%). Maxillary molars were the most common root canal treated teeth with fracture. Within the limits of this study, it is seen that tooth fracture is the more common in root canal treated teeth. Therefore, attempts to be made to reduce tooth fractures by eliminating the etiological agents.

Keywords: Association; Mandibular molars; Root canal treatment; Tooth fractures; Vertical fractures.

1. INTRODUCTION

Tooth fractures can be grouped into five major groups in terms of severity(1). This includes :craze lines; fractured cusp;cracked tooth; vertical root fracture; split tooth.

A fractured tooth is a tooth in which there is either a partial or complete cracking in the structure of the tooth(2).In a fractured tooth a stress plane commonly occurs. A stress plane occurs due to occlusal forces that are directly imposed on the tooth which during a masticatory cycle can cause an instance of higher stress to occur within the stress plane. This higher stress ultimately leads to fracture of the teeth. As the fracture plane expands, the rate of fracture of the stress plane also accelerates, due to proportionately increased stress being put on the remaining non fractured areas of the teeth.

According to literature, tooth fracture is the third most common reason for extraction of an endodontically treated teeth (3,4). Vertical root fracture is the most important threat to the tooth's prognosis during and after root canal therapy. However, the clinical scenario of vertical root fracture may resemble a periodontal disease or failed root canal treatment. Therefore prompt diagnosis is much necessary.

The greater the extension of the crack line/fracture line, the greater is the severity of trauma and damage to the tooth structure would be. If a tooth fracture occurs ,the main damage in Ellis class III fractures would be to the crown, where it is the root in Ellis class VI fractures. The etiology of tooth fracture can be due to some dental wedging forces, improper occlusion or some iatrogenic factors 5(5,6).

Evidence shows that root canal treated teeth and associated vertical fractures have a very poor prognosis especially on the maxillary and mandibular posterior teeth, in which the pulp chamber floor has a lower thickness and strength due to presence of furcation. In such teeth, crack propagation causes tooth splitting and exposure of periodontal ligament to oral microbial flora and saliva^(7,8). Previously our team has a rich experience in working on various research projects across multiple disciplines The (9-11)(12-23).

Thus, aim of the study was to find the association of root canal treated teeth and tooth fractures and to compare them with non-root canal treated teeth and tooth fractures.

2. MATERIALS AND METHODS

1. Study Setting And Study Design

In this retrospective cross sectional study we reviewed case records of around 86,000 patients who reported to the dental hospital from June 2019 - March 2020 among which 147 patients who satisfied the inclusion criteria were recruited for the study. Digital database was used to retrieve the data. Ethical approval was obtained from the institutional ethical committee(Ethical approval number:SDC/SIHEC/2020/DIASDATA/0619-0320). Patients who visited the out patient department were chosen by a non-probability sampling method. This study included both males and females of the age group - 17 - 75 years of age. Patients who had symptomatic complete fracture of the tooth were included in the study. The exclusion criteria of this study was patients who had Ellis Class I/II/III fractures; patients who had any systemic illness.

2. Data Collection

Digital case records of all the patients were checked to identify teeth with root canal fracture. Radiographs of each patient were used to identify the fracture and status of root canal treatment done.IOPA and intra oral photographs were used to cross verify the data. Relevant data such as Age, gender, teeth involved were noted. Repeated and incomplete data records were excluded.

3.Statistical Analysis

Data was entered in Microsoft Excel Sheet and later exported to SPSS software(version 20.0) for statistical analysis. Variable definition process was done. Both descriptive (eg. Frequency) and inferential statistics was employed. Chi square test was employed for inferential statistics. Level of significance was set at p < 0.05 for this study.

3. RESULTS AND DISCUSSION

According to the results of the present study root canal treated teeth (53.7%) had the highest incidence of tooth fracture compared to non-root canal treated teeth (46.3%) [Table 1 and Figure 1].Tooth fracture was the highest in maxillary molars (38.1%) followed by mandibular molars (31.3%),maxillary premolars(14.3%). It was the least in mandibular anteriors(1.4%) [Table 2 and figure 2]. No statistical significant difference was found between fracture and type of

teeth.(p = 0.35). Maxillary molars were the most common teeth fractured incase of both root canal treated and non root canal treated teeth.[Figure 3].Root canal treated teeth fractures were the most common among the age group 31-60 years. No statistical significance between association of age and tooth fractures (p = 0.25). In patients of 17-30 years and 61-75 years age group non root canal treated teeth had the highest incidence of fractures.[Figure 4]

ROOT CANAL TREATMENT DONE	Frequency	Percent
YES	79	53.7
NO	68	46.3
Total	147	100

Table 1: Frequency and percentage of tooth fractures associated with root canal treatment. It shows that 53.7% of the fractured teeth were root canal treated whereas 46.3% of the fractured teeth had not undergone any root canal treatment.

TOOTH INVOLVED	Frequency	Percent
Maxillary anteriors	18	12.2
Maxillary premolars	21	14.3
Maxillary molars	56	38.1
Mandibular anteriors	2	1.4
Mandibular premolars	4	2.7
Mandibular molars	46	31.3
Total	147	100

Table 2: Frequency and percentage of tooth involved in fractures. It shows that the highest tooth fractures were seen in maxillary molars(38.1%) followed by mandibular molars(31.3%). It was the least in mandibular anteriors (1.4%)

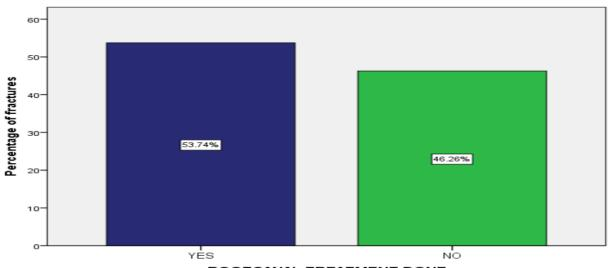

ROOTCANAL TREATMENT DONE

Figure 1: Bar graph depicting the percentage distribution of tooth fractures. X-axis denotes the root canal treatment and Y- axis denotes the percentage of tooth fractures. It shows that 53.7% of the fractured teeth were root canal treated whereas 46.3% of the fractured teeth had not undergone any root canal treatment.

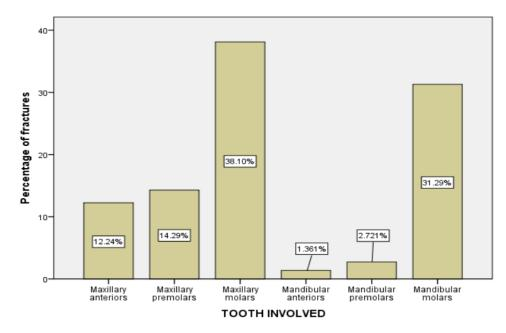

Figure 2: Bar graph depicting the percentage distribution of tooth fractures. X-axis denotes the tooth involved in fracture and Y- axis denotes the percentage of tooth fractures. It shows that the highest tooth fractures were seen in maxillary molars(38.1%) followed by mandibular molars(31.3%). It was the least in mandibular anteriors (1.4%)

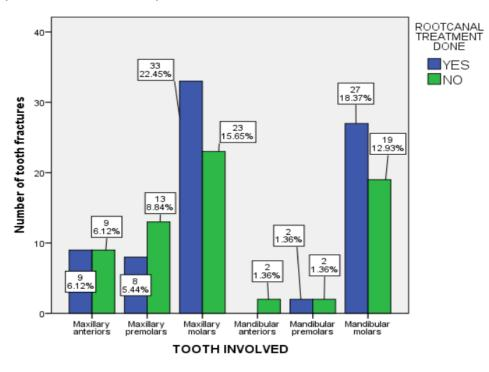

Figure 3 : Bar graph depicts the distribution of tooth fractures according to the tooth involved in fracture. X- axis denotes the tooth and Y- axis denotes the count of tooth fracture. Pearson chi square test; p value:0.35(>0.05)- not

significant. Maxillary molars were the most common teeth for tooth fracture in both root canal treated and non root canal treated teeth. Hence no significant association between tooth fractures and tooth involvement in fracture.

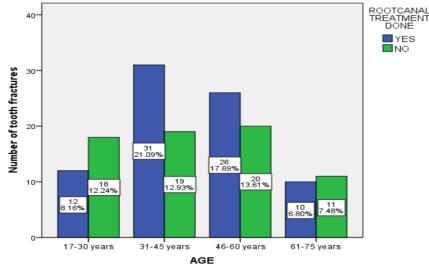

Figure 4: Bar graph depicts the distribution of tooth fractures according to age. X- axis denotes the age of the patient and Y- axis denotes the count of tooth fracture.Pearson chi square test ;p value:0.25(>0.05)- not significant. Root canal treated teeth fractures were the most common among the age 31- 45 years whereas it was the least among 61-75 years of age. Hence no significant association between age and tooth fractures.

According to this study it was seen that tooth fracture was more prevalent in the tooth which has undergone root canal treatment (53.7%). Similar results were reported by Olcay et al and Tamse, (24,25) in their literature. Various studies have reported for the causes of vertical root fractures. The main factor is the changes in dentin characteristics. Dentin of pulpless teeth exhibit more plastic deformation than does that of normal teeth. This plastic deformation is attributed to the changes in collagen cross linking in root dentin (26)

Nevertheless, residual dentin thickness also plays an important role after removal of intracanal procedures. Excessive enlargement during coronal preparation or post space preparation can compromise dentin thickness (27–29).Long term calcium hydroxide as a root canal dressing may increase the risk of fracture.(30) In non-root canal treated teeth, root canal anatomy plays a pivotal role. Roots narrower in the mesiodistal direction, developmental depressions reduced curvature radius of roots, Root canal width to width of the total root influences the risk of root fractures (31)

Tooth fracture is common among the age group 31-45 years of age in root canal treated teeth according to this study. This is contradictory to the study done by Fuss et al (32) who reported that tooth fracture is most common above 40 years of age. According to Khasnis et al (33) tooth fractures are more common in root canal treated teeth than non-root canal treated teeth. This finding is in agreement with results of the current study. The teeth are more susceptible to fractures following endodontic treatment. Correct fabrication of post and cores; crowns etc. can help to decrease the frequency of tooth fractures and increase the success rate of root canal treated teeth.

Cone Beam Computed Tomography (34) has been used successfully for the early detection of root fracture in both endodontically and non-endodontically treated teeth as observed in many studies. It is more sensitive and accurate in the detection of vertical root fractures as compared to conventional and digital radiography. It has been shown that the presence of root canal filling does not significantly influence the accuracy but reduces specificity, in detection of vertical root fracture by CBCT. In an vitro study, CBCT has been used successfully for diagnosing simulated vertical root fractures of thicknesses 0.5 mm, 1 mm, 1.5 mm and 2 mm in extracted teeth. CBCT has been shown to be more accurate in vertical root fracture with thickness of 0 to 2 mm. (35) Early detection of vertical root fractures avoids unnecessary bone loss, which can result in difficulty in reconstructing a bone area, where implants are the treatment of choice in future. Our institution is passionate about high quality evidence based research and has excelled in various fields ((36–46).

4. CONCLUSION

Within the limits of this study, it is seen that tooth fracture is the more common in root canal treated teeth. Tooth fractures are difficult to diagnose and treat. Though, many treatment options have been suggested by authors but none has been proved to be successful in the long run. Therefore attempts to reduce the tooth fractures associated with root canal treatment to be reduced by the elimination of etiological agents.

5. ACKNOWLEDGEMENT

We would like to acknowledge the management of Saveetha Dental college for allowing us to review the patients case records.

6. AUTHORS CONTRIBUTIONS

First author (Hemashree J) performed the analysis, and interpretation and wrote the manuscript.Second author (Dr. Iffat Nasim) contributed to conception, data design, analysis, interpretation and critically revised the manuscript. Third author (Dr.Manjari Chaudhary) participated in the study and revised the manuscript. All the three authors have discussed the results and contributed to the final manuscript.

7. CONFLICT OF INTEREST

None declared

8. REFERENCES

- 1. Mahgoli HA, Arshad M, Rasouli K. Restoration of endodontically treated cracked maxillary teeth: A case series. Clin Case Rep. 2019 Oct;7(10):1951–6.
- 2. Mamoun JS, Napoletano D. Cracked tooth diagnosis and treatment: An alternative paradigm. Eur J Dent. 2015 Apr;9(2):293–303.
- 3. Touré B, Faye B, Kane AW, Lo CM, Niang B, Boucher Y. Analysis of reasons for extraction of endodontically treated teeth: a prospective study. J Endod. 2011 Nov;37(11):1512–5.
- 4. Alesia K, Khalil HS. Reasons for and patterns relating to the extraction of permanent teeth in a subset of the Saudi population. Clin Cosmet Investig Dent. 2013 Jul 30;5:51–6.
- González-López S, González-Villafranca MP, Bolaños-Carmona MV, Menéndez-Nuñez M. A new approach to endodontic treatment and operative procedure in nonendodontically treated posterior crown root fractures. Oral Surg Oral Med Oral Pathol Oral Radiol Endod. 2009 Nov;108(5):e106–10.
- 6. Rivera EM, Walton RE. Longitudinal tooth cracks and fractures: an update and review. Endod Topics. 2015 Nov 25;33(1):14–42.
- Seo D-G, Yi Y-A, Shin S-J, Park J-W. Analysis of factors associated with cracked teeth. J Endod. 2012 Mar;38(3):288–92.
- 8. PradeepKumar AR, Shemesh H, Chang JW-W, Bhowmik A, Sibi S, Gopikrishna V, et al. Preexisting Dentinal Microcracks in Nonendodontically Treated Teeth: An Ex Vivo Micro-computed Tomographic Analysis. J Endod. 2017 Jun;43(6):896–900.
- 9. Hafeez N, Others. Accessory foramen in the middle cranial fossa. Research Journal of Pharmacy and Technology. 2016;9(11):1880.
- Krishnan RP, Ramani P, Sherlin HJ, Sukumaran G, Ramasubramanian A, Jayaraj G, et al. Surgical Specimen Handover from Operation Theater to Laboratory: A Survey. Ann Maxillofac Surg. 2018 Jul;8(2):234–8.
- 11. Somasundaram S, Ravi K, Rajapandian K, Gurunathan D. Fluoride content of bottled drinking water in Chennai, Tamilnadu. J Clin Diagn Res. 2015;9(10):ZC32.
- Felicita AS, Sumathi Felicita A. Orthodontic extrusion of Ellis Class VIII fracture of maxillary lateral incisor – The sling shot method [Internet]. Vol. 30, The Saudi Dental Journal. 2018. p. 265–9. Available from: http://dx.doi.org/10.1016/j.sdentj.2018.05.001
- 13. Kumar S, Rahman R. Knowledge, awareness, and practices regarding biomedical waste management among undergraduate dental students. Asian J Pharm Clin Res. 2017 Aug 1;10(8):341.
- 14. Gurunathan D, Shanmugaavel AK. Dental neglect among children in Chennai. J Indian Soc Pedod Prev

Dent. 2016 Oct 1;34(4):364.

- 15. Sneha S, Others. Knowledge and awareness regarding antibiotic prophylaxis for infective endocarditis among undergraduate dental students. Asian Journal of Pharmaceutical and Clinical Research. 2016;154–9.
- Dhinesh B, Isaac JoshuaRamesh Lalvani J, Parthasarathy M, Annamalai K. An assessment on performance, emission and combustion characteristics of single cylinder diesel engine powered by Cymbopogon flexuosus biofuel. Energy Convers Manage. 2016 Jun 1;117:466–74.
- 17. Choudhari S, Thenmozhi MS. Occurrence and Importance of Posterior Condylar Foramen. Laterality. 2016;8:11–43.
- Paramasivam A, Vijayashree Priyadharsini J, Raghunandhakumar S. N6-adenosine methylation (m6A): a promising new molecular target in hypertension and cardiovascular diseases. Hypertens Res. 2020 Feb;43(2):153–4.
- 19. Wu F, Zhu J, Li G, Wang J, Veeraraghavan VP, Krishna Mohan S, et al. Biologically synthesized green gold nanoparticles from Siberian ginseng induce growth-inhibitory effect on melanoma cells (B16). Artif Cells Nanomed Biotechnol. 2019 Dec;47(1):3297–305.
- Palati S, Ramani P, Shrelin H, Sukumaran G, Ramasubramanian A, Don KR, et al. Knowledge, Attitude and practice survey on the perspective of oral lesions and dental health in geriatric patients residing in old age homes [Internet]. Vol. 31, Indian Journal of Dental Research. 2020. p. 22. Available from: http://dx.doi.org/10.4103/ijdr.ijdr_195_18
- 21. Saravanan M, Arokiyaraj S, Lakshmi T, Pugazhendhi A. Synthesis of silver nanoparticles from Phenerochaete chrysosporium (MTCC-787) and their antibacterial activity against human pathogenic bacteria. Microb Pathog. 2018 Apr;117:68–72.
- 22. GovinDaraju L, Gurunathan D. Effectiveness of Chewable Tooth Brush in Children-A Prospective Clinical Study. J Clin Diagn Res. 2017;11(3):ZC31.
- 23. Vijayakumar Jain S, Muthusekhar MR, Baig MF, Senthilnathan P, Loganathan S, Abdul Wahab PU, et al. Evaluation of Three-Dimensional Changes in Pharyngeal Airway Following Isolated Lefort One Osteotomy for the Correction of Vertical Maxillary Excess: A Prospective Study. J Maxillofac Oral Surg. 2019 Mar;18(1):139–46.
- Olcay K, Ataoğlu H, Belli S. PREVALENCE OF VERTICAL ROOT FRACTURE IN EXTRACTED ENDODONTICALLY TREATED TEETH: A PROSPECTIVE STUDY. Cumhuriyet Dental Journal. 2017 May 7;25–25.
- 25. Tamse A. Vertical root fractures in endodontically treated teeth: diagnostic signs and clinical management. Endodontic Topics. 2006 Mar;13(1):84–94.
- 26. Barkhordar RA, Kempler D, Knapp J. Mesiodistal root fracture. Three case reports. Oral Surg Oral Med Oral Pathol. 1988 Mar;65(3):343–8.
- 27. Morfis AS. Vertical root fractures. Oral Surg Oral Med Oral Pathol. 1990 May;69(5):631-5.
- 28. Goodacre CJ, Spolnik KJ. The prosthodontic management of endodontically treated teeth: a literature review. Part I. Success and failure data, treatment concepts. J Prosthodont. 1994 Dec;3(4):243–50.
- 29. Selden HS. Repair of incomplete vertical root fractures in endodontically treated teeth--in vivo trials. J Endod. 1996 Aug;22(8):426–9.
- 30. Saw LH, Messer HH. Root strains associated with different obturation techniques. J Endod. 1995 Jun;21(6):314–20.
- 31. Oliet S. Treating vertical root fractures. J Endod. 1984 Aug;10(8):391-6.
- 32. Fuss Z, Lustig J, Katz A, Tamse A. An evaluation of endodontically treated vertical root fractured teeth: impact of operative procedures. J Endod. 2001 Jan;27(1):46–8.
- Journal of Conservative Dentistry (JCD): Table of Contents [Internet]. [cited 2020 Jun 6]. Available from: http://www.jcd.org.in/article.asp?issn=0972-0707;year=2014;volume=17;issue=2;spage=103;epage=110;aulast=Khasnis
- Ramanathan S, Solete P. Cone-beam Computed Tomography Evaluation of Root Canal Preparation using Various Rotary Instruments: An in vitro Study. J Contemp Dent Pract. 2015 Nov 1;16(11):869–72.
- 35. Ozer SY. Detection of vertical root fractures of different thicknesses in endodontically enlarged teeth by cone beam computed tomography versus digital radiography. J Endod. 2010 Jul;36(7):1245–9.
- 36. Vijayashree Priyadharsini J. In silico validation of the non-antibiotic drugs acetaminophen and ibuprofen as antibacterial agents against red complex pathogens. J Periodontol. 2019 Dec;90(12):1441–8.
- Pc J, Marimuthu T, Devadoss P. Prevalence and measurement of anterior loop of the mandibular canal using CBCT: A cross sectional study. Clin Implant Dent Relat Res [Internet]. 2018; Available from: https://europepmc.org/article/med/29624863

- Ramesh A, Varghese S, Jayakumar ND, Malaiappan S. Comparative estimation of sulfiredoxin levels between chronic periodontitis and healthy patients - A case-control study. J Periodontol. 2018 Oct;89(10):1241–8.
- 39. Ramadurai N, Gurunathan D, Samuel AV, Subramanian E, Rodrigues SJL. Effectiveness of 2% Articaine as an anesthetic agent in children: randomized controlled trial. Clin Oral Investig. 2019 Sep;23(9):3543–50.
- 40. Sridharan G, Ramani P, Patankar S, Vijayaraghavan R. Evaluation of salivary metabolomics in oral leukoplakia and oral squamous cell carcinoma. J Oral Pathol Med. 2019 Apr;48(4):299–306.
- 41. Ezhilarasan D, Apoorva VS, Ashok Vardhan N. Syzygium cumini extract induced reactive oxygen speciesmediated apoptosis in human oral squamous carcinoma cells. J Oral Pathol Med. 2019 Feb;48(2):115–21.
- 42. Mathew MG, Samuel SR, Soni AJ, Roopa KB. Evaluation of adhesion of Streptococcus mutans, plaque accumulation on zirconia and stainless steel crowns, and surrounding gingival inflammation in primary molars: Randomized controlled trial. Clin Oral Investig. 2020;1–6.
- 43. Samuel SR. Can 5-year-olds sensibly self-report the impact of developmental enamel defects on their quality of life? Int J Paediatr Dent. 2021 Mar;31(2):285–6.
- 44. R H, Hannah R, Ramani P, Ramanathan A, R JM, Gheena S, et al. CYP2 C9 polymorphism among patients with oral squamous cell carcinoma and its role in altering the metabolism of benzo[a]pyrene [Internet]. Vol. 130, Oral Surgery, Oral Medicine, Oral Pathology and Oral Radiology. 2020. p. 306–12. Available from: http://dx.doi.org/10.1016/j.oooo.2020.06.021
- 45. Chandrasekar R, Chandrasekhar S, Sundari KKS, Ravi P. Development and validation of a formula for objective assessment of cervical vertebral bone age. Prog Orthod. 2020 Oct 12;21(1):38.
- 46. Vijayashree Priyadharsini J, Smiline Girija AS, Paramasivam A. In silico analysis of virulence genes in an emerging dental pathogen A. baumannii and related species. Arch Oral Biol. 2018 Oct;94:93–8.