Turkish Online Journal of Qualitative Inquiry (TOJQI) Volume 12, Issue 5, June 2021: 1733- 1741

A retrospective analysis of root canal treatment done in maxillary premolars with non carious cervical lesions in patients attending a private dental institution in chennai

Vunnam Sai Charan

Saveetha Dental College And Hospitals Saveetha Institute Of Medical And Technical Sciences Saveetha University Chennai, India

Dr. Mahalakshmi

Senior Lecturer, Department of Endodontics, Saveetha Dental College And Hospitals Saveetha Institute Of Medical And Technical Sciences Saveetha University Chennai, India

Dr. Kiran Kumar Pandurangan

Senior Lecturer, Department of Prosthodontics, Saveetha Dental College And Hospitals Saveetha Institute Of Medical And Technical Sciences Saveetha University Chennai, India

ABSTRACT:

Tooth hypersensitivity is defined as pain caused by a non noxious stimulus. Teeth with exposed dentin or gingival recession are subject to dentin hypersensitivity. Tooth hypersensitivity can occur owing to abrasion, erosion and abfraction. Non-carious cervical lesions are most common in the middle to older age group. So the aim of our study was to report the number of root canal treatment done in maxillary premolars with non-carious cervical lesions. 150 patients case records with maxillary premolars in which root canal treatment was done was taken as the study population. Results were obtained and statistically analysed through SPSS software. Chi square test was done with age, gender and tooth number as parameters. The analysis showed that out of the 150 case records examined 25 cases had root canal treatment done due to non-carious cervical lesions. Within the limitations of our study, it has been concluded that most of the root canal therapies are done in older age group mainly due to abrasions, erosion and abfraction. So when encountering hypersensitivity or pain in older age group, non-carious cervical lesions should be considered as the main etiology.

Keywords: Dentin hypersensitivity; Gingival recession; Non-carious cervical lesions; Root canal treatment.

INTRODUCTION:

Tooth hypersensitivity is defined as pain caused by a non noxious stimulus. Teeth with exposed dentin or gingival recession are subject to dentin hypersensitivity.¹ Tooth hypersensitivity can occur owing to abrasion, erosion or attrition of the enamel surface, which exposes the underlying dentin, or to gingival recession,² which exposes the root surface.³ Such exposed surfaces near the gingival crest are referred to as "NCCLs."⁴ Hypersensitivity generally is

ascribed to fluid flow in open dentin tubules exposed by lesion progression.⁵The authors of a comprehensive 2011 review regarding the etiology and prevalence of NCCLs pointed out the multifactorial causes of these lesions, including occlusion (abfraction) as a contributing factor.⁵ This review, when extended to consider restorative strategies, led the authors to suggest RBC restoration of these lesions on the basis of the results of studies one year or more in duration.⁶ Results from a 1998 study of dentists' diagnosis and treatment of NCCLs indicated that the majority treated NCCLs via restoration, confirming earlier findings by Bader and colleagues.⁷ Guidelines published by the American Academy of Operative Dentistry in 2003 suggest a more conservative approach.⁸ Much of the clinical research regarding NCCLs in the last few years has concentrated on bonding agents and the type of RBC used in the restoration.⁹ The factors affecting bonding to cervical dentin also have been reviewed. Other reviews of the etiology and management of NCCLs appeared in 2011.¹⁰ Investigators in an extensive 1994 review of the etiology of NCCLs discussed the multifactorial causes of these lesions, and several subsequent reviews supported its contentions.¹¹ Bader and colleagues1 established these causes of NCCLs in a case-control study.¹² Prevalence and risk factors reported in China in 201124 and previously in Trinidad are in line with findings in the United States and Europe. Although a review of articles published before 2005 showed little evidence that occlusion causes NCCLs, occlusion more recently was implicated as an important factor in several reviews.¹³ Results from the most recent comprehensive review of clinical studies suggests that this relationship still is in question, and proponents of abfraction noted the multifactorial etiology for NCCLs as the basis for a substantial proportion of these lesions.¹⁴The most comprehensive clinical study of NCCLs is that of Lussi and Schaffner, who examined 204 participants in two age groups (26–30and 46–50 years).¹⁵ At six years after evaluation, each of 55 participants was reexamined by the treating dentist by using the same indexes. NCCL defects were more pronounced in the older group at each recall. Lesions exhibited a distinct progression, and multiple regression analysis revealed that the progression of wedge-shaped lesions positively correlated with frequency of toothbrushing and age. Hyper- sensitivity remained the same as these lesions progressed. Lesion development and progression also has been followed in a dental student population. Sleep bruxism appears to be related to NCCLs.Previously our team has a rich experience in working on various research projects across multiple 16-1819-30 disciplines The

MATERIALS AND METHODS:

The present study was conducted in the department of conservative dentistry and endodontics, Saveetha dental college and hospitals. 150 patients case records with maxillary premolars in which root canal treatment was done was taken as the study population. Results were obtained and statistically analysed through SPSS software (version 9.0.2.) Inclusion criteria: patient aged between 17 to 80, endodontically treated maxillary premolars. Exclusion criteria: Root canal treated molars, canines and incisors. The collected data was entered in Microsoft excel sheet and grouping of parameters done in excel sheet . The three parameters in these studies were age of the patient, gender, tooth number. After grouping of parameters, data were analysed using SPSS software . The statistical analysis between different groups was carried out using chi square test, which was done to compare root canal treated premolars with three parameters - age, gender, teeth number.

RESULTS & DISCUSSION:

The analysis showed that out of the 150 case records examined 25 cases had root canal treatment done due to noncarious cervical lesions. The most common affected group was 39 years, followed by 52 years and 36 years. Females were more affected than males in gender distribution .14 was the mostly affected tooth due to NCCL followed by 24. Graph 1 shows association between age and root canal therapies with cervical lesions X axis shows age distribution and Y shows frequency of root canal therapies done in non carious cervical lesions. Graph 2 shows association of gender distribution and root canal therapies done in non carious cervical lesions. X axis shows gender distribution Y axis shows frequency of root canal therapies non carious cervical lesions. Graph 3 shows association of root canal therapies done in non carious cervical lesions. Graph 3 shows association of root canal therapies done in non carious cervical lesions. Chi square test was performed and it was found that the Pvalue to be <0.05 which shows a positive correlation between the two parameters(gender and tooth no).Our findings indicate that, across the limited time course of this study, there was no statistically significant difference between clinician-stimulated or patient-reported sensitivity reduction in NCCLs between the restoration and sealant treatments. ³¹ Whether these findings will hold for longer periods remains to be determined. The low loss rates for both groups by six months (3 percent or less) and continuing reduction in sensitivity across time suggest that these treatments generally are successful; but the range in sensitivity scores was 0 to 8 for the sealant group and 0 to 7 for the restoration group at six months, indicating that the treatment was not effective for some participants.^{32 33} In laboratory evaluations of replicas, the sealant did not appear to be wearing at the six-month recall. Considering the comparative cost and time involved, the use of the one-step self-etching bonding agent followed by coating with a hydrophilic sealant appears effective as compared with restoration across the limited time of this study.³⁴ Ideally, the active-treatment participants in our study would have been recalled at two years and the groups compared again, but funding did not permit this.We found the potassium nitrate dentifrice to reduce sensitivity significantly at each recall.^{35 36} Results from a previous study of a 5 percent potassium nitrate-containing dentifrice in reducing sensitivity indicated continued effectiveness across four- and 12-week recalls.51 Such a continuing effect was noted in 2011 in a six-month study in which investigators used a dentifrice containing calcium sodium phosphosilicate with and without an in-office application of a paste formulation.52 Investigators have published reviews of recent desensitizing formulations and their associated clinical studies.³⁷Only a few studies of desensitizing dentifrices extend beyond eight weeks' duration, and most are completed at 12 weeks as per label requirements. It remains to be determined whether the continued reduction in sensitivity we observed in the dentifrice group would continue across time and become equivalent to that of the other treatments. It also remains to be determined from our data if there is a relationship between open dentin tubules observed in clinical replicas and the effectiveness of the dentifrice. The inclusion criterion of NCCLs at least 1 mm in depth defines a lesion that may differ from the traditional initial sensitive depression in dentin, which may be site and depth dependent. The deeper lesions in our study may initiate defensive pulpal reactions that self-limit hypersensitivity and may be a confounding variable in long-term dentifrice studies.³⁸ ³⁹ Regardless of the NCCL depth, different loading sites showed strain fluctuations in this study. The stress was prominent when loading at the buccal or lingual cusp (BI, BC, LI, or LC) and obscure when loading at the proximal marginal ridge or fissure site (M, D, or CO), under the strain used in this study. Another report has mentioned that the cusps exert a bending effect that induces prominent tensile strain at the reciprocal site, while the central pit has a shortening and barreling effect on the crown. However, the marginal ridge deviates from the bucco-lingual line axis with more restrictions from the proximal enamel, leading to a smaller value. The results of strain at the buccal and lingual cusps in this study were consistent with Kuroe's report indicating that the loading site plays an important role in the strain pattern and magnitude and could exaggerate the stain distribution in NCCLs.⁴⁰ Although the tensile strain exerted from LC and LI (considered be related to the formation of abfraction became smaller with increasing NCCL depth, the persistent appearance of tensile strain from such loading sites may imply the prolonged exertion of destructive stresses on the surrounding hydroxyapatite, which could worsen the configuration of the NCCL.

Both buccal-side strains at each depth measured in both coronal and root NCCLs recovered ,approximately to the strain values of the intact tooth after resin composite restoration. In particular, the buccal sides of teeth with NCCL (1.5) prominently returned to normal after restoration, with no difference in relation to NCCL location (p > 0.05). The importance of restoring NCCL defects instead of ignoring them has been discussed by Grippo in the context of engineering principles. The strain recovery of the resin-restored-NCCL teeth in this study confirmed the necessity of restoration of NCCLs, as proposed by Grippo . The result of our study strongly suggests that an appropriate resin composite restorative stresses caused by occlusal loading. In other words, the suitable application of an adhesive/resin composite to an NCCL not only restores the normal morphology and function [32], but also restores the stress distribution to its original condition. This might prevent the further deterioration of the cervical tooth structure and maintain normal tooth function. Therefore, the hypothesis that the depth of an NCCL is an influencing factor and that NCCLs can be treated by resin composite restoration to recover its original condition was supported. Based on our findings, it is recommended that an NCCL deeper than 1.5 mm should be treated aggressively. Failure to address an NCCL of this depth may cause progressive dentin destruction, hypersensitivity, and unexpected pulpitis.

There was no periodontal ligament like material used to mimic the clinical condition in this study. Periodontal ligament is known to play an important role of acting as a medium of force transfer during mastication .Therefore, the strain distribution around the cervical region of an NCCL-tooth might be higher than normal in-vivo conditions. It is important to add that the periodontal ligament can inhibit excessive stresses and hence, is necessary for simulating normal clinical conditions. This issue should be considered in future studies. Furthermore, the bonding between the restoration and the tooth was performed on sound dentin of the artificially prepared NCCLs instead of on sclerotic dentin. However, sclerotic dentin is usually observed in the dentinal portion of NCCLs, and the bond strength to sclerotic dentin has been reported to be lower than the bond strength to normal cervical dentin due to the different

degree of hypermineralization in sclerotic dentin .Further studies addressing the presence of sclerotic dentin in teeth with cervical NCCLs are necessary to examine the strain recovery in NCCL. Our institution is passionate about high quality evidence based research and has excelled in various fields ($^{41-51}$.

CONCLUSION:

Out of 150 root canal therapies done in maxillary premolars 25 RCTs were due to non carious cervical lesions. It has been concluded that most of the root canal therapies are done in older age group mainly due to abrasions, erosion and abfraction. So when encountering hypersensitivity or pain in older age group, non-carious cervical lesions should be considered as the main etiology.

REFERENCES:

- 1. Ramamoorthi S, Nivedhitha MS, Divyanand MJ. Comparative evaluation of postoperative pain after using endodontic needle and EndoActivator during root canal irrigation: A randomised controlled trial. Aust Endod J. 2015 Aug;41(2):78–87.
- 2. Ramanathan S, Solete P. Cone-beam Computed Tomography Evaluation of Root Canal Preparation using Various Rotary Instruments: An in vitro Study. J Contemp Dent Pract. 2015 Nov 1;16(11):869–72.
- Siddique R, Sureshbabu NM, Somasundaram J, Jacob B, Selvam D. Qualitative and quantitative analysis of precipitate formation following interaction of chlorhexidine with sodium hypochlorite, neem, and tulsi. J Conserv Dent. 2019 Jan;22(1):40–7.
- R R, Rajakeerthi R, Ms N. Natural Product as the Storage medium for an avulsed tooth A Systematic Review [Internet]. Vol. 22, Cumhuriyet Dental Journal. 2019. p. 249–56. Available from: http://dx.doi.org/10.7126/cumudj.525182
- Rajendran R, Kunjusankaran RN, Sandhya R, Anilkumar A, Santhosh R, Patil SR. Comparative Evaluation of Remineralizing Potential of a Paste Containing Bioactive Glass and a Topical Cream Containing Casein Phosphopeptide-Amorphous Calcium Phosphate: An in Vitro Study [Internet]. Vol. 19, Pesquisa Brasileira em Odontopediatria e Clínica Integrada. 2019. p. 1–10. Available from: http://dx.doi.org/10.4034/pboci.2019.191.61
- Hussainy SN, Nasim I, Thomas T, Ranjan M. Clinical performance of resin-modified glass ionomer cement, flowable composite, and polyacid-modified resin composite in noncarious cervical lesions: Oneyear follow-up. J Conserv Dent. 2018 Sep;21(5):510–5.
- 7. Kumar D, Antony S. Calcified Canal and Negotiation-A Review. Research Journal of Pharmacy and Technology. 2018;11(8):3727–30.
- 8. Ravinthar K, Others. Recent Advancements in Laminates and Veneers in Dentistry. Research Journal of Pharmacy and Technology. 2018;11(2):785–7.
- Noor SSSE, S Syed Shihaab, Pradeep. Chlorhexidine: Its properties and effects [Internet]. Vol. 9, Research Journal of Pharmacy and Technology. 2016. p. 1755. Available from: http://dx.doi.org/10.5958/0974-360x.2016.00353.x
- 10. Teja KV, Ramesh S, Priya V. Regulation of matrix metalloproteinase-3 gene expression in inflammation: A molecular study. J Conserv Dent. 2018 Nov;21(6):592–6.
- 11. Janani K, Palanivelu A, Sandhya R. Diagnostic accuracy of dental pulse oximeter with customized sensor holder, thermal test and electric pulp test for the evaluation of pulp vitality: an in vivo study. Brazilian Dental Science. 2020;23(1):8.
- Jose J, P. A, Subbaiyan H. Different Treatment Modalities followed by Dental Practitioners for Ellis Class 2 Fracture – A Questionnaire-based Survey [Internet]. Vol. 14, The Open Dentistry Journal. 2020. p. 59– 65. Available from: http://dx.doi.org/10.2174/1874210602014010059
- Teja KV, Ramesh S. Shape optimal and clean more. Saudi Endodontic Journal [Internet]. 2019; Available from: http://www.saudiendodj.com/article.asp?issn=1658-5984;year=2019;yolume=9;issue=3;spage=235;epage=236;aulast=Teja
- 14. Manohar MP, Sharma S. A survey of the knowledge, attitude, and awareness about the principal choice of intracanal medicaments among the general dental practitioners and nonendodontic specialists. Indian J Dent Res. 2018 Nov;29(6):716–20.
- 15. Nandakumar M, Nasim I. Comparative evaluation of grape seed and cranberry extracts in preventing

enamel erosion: An optical emission spectrometric analysis. J Conserv Dent. 2018 Sep;21(5):516-20.

- 16. Hafeez N, Others. Accessory foramen in the middle cranial fossa. Research Journal of Pharmacy and Technology. 2016;9(11):1880.
- 17. Krishnan RP, Ramani P, Sherlin HJ, Sukumaran G, Ramasubramanian A, Jayaraj G, et al. Surgical Specimen Handover from Operation Theater to Laboratory: A Survey. Ann Maxillofac Surg. 2018 Jul;8(2):234–8.
- 18. Somasundaram S, Ravi K, Rajapandian K, Gurunathan D. Fluoride content of bottled drinking water in Chennai, Tamilnadu. J Clin Diagn Res. 2015;9(10):ZC32.
- 19. Felicita AS, Sumathi Felicita A. Orthodontic extrusion of Ellis Class VIII fracture of maxillary lateral incisor The sling shot method [Internet]. Vol. 30, The Saudi Dental Journal. 2018. p. 265–9. Available from: http://dx.doi.org/10.1016/j.sdentj.2018.05.001
- 20. Kumar S, Rahman R. Knowledge, awareness, and practices regarding biomedical waste management among undergraduate dental students. Asian J Pharm Clin Res. 2017 Aug 1;10(8):341.
- 21. Gurunathan D, Shanmugaavel AK. Dental neglect among children in Chennai. J Indian Soc Pedod Prev Dent. 2016 Oct 1;34(4):364.
- 22. Sneha S, Others. Knowledge and awareness regarding antibiotic prophylaxis for infective endocarditis among undergraduate dental students. Asian Journal of Pharmaceutical and Clinical Research. 2016;154–9.
- Dhinesh B, Isaac JoshuaRamesh Lalvani J, Parthasarathy M, Annamalai K. An assessment on performance, emission and combustion characteristics of single cylinder diesel engine powered by Cymbopogon flexuosus biofuel. Energy Convers Manage. 2016 Jun 1;117:466–74.
- 24. Choudhari S, Thenmozhi MS. Occurrence and Importance of Posterior Condylar Foramen. Laterality. 2016;8:11–43.
- Paramasivam A, Vijayashree Priyadharsini J, Raghunandhakumar S. N6-adenosine methylation (m6A): a promising new molecular target in hypertension and cardiovascular diseases. Hypertens Res. 2020 Feb;43(2):153–4.
- 26. Wu F, Zhu J, Li G, Wang J, Veeraraghavan VP, Krishna Mohan S, et al. Biologically synthesized green gold nanoparticles from Siberian ginseng induce growth-inhibitory effect on melanoma cells (B16). Artif Cells Nanomed Biotechnol. 2019 Dec;47(1):3297–305.
- 27. Palati S, Ramani P, Shrelin H, Sukumaran G, Ramasubramanian A, Don KR, et al. Knowledge, Attitude and practice survey on the perspective of oral lesions and dental health in geriatric patients residing in old age homes [Internet]. Vol. 31, Indian Journal of Dental Research. 2020. p. 22. Available from: http://dx.doi.org/10.4103/ijdr.ijdr_195_18
- 28. Saravanan M, Arokiyaraj S, Lakshmi T, Pugazhendhi A. Synthesis of silver nanoparticles from Phenerochaete chrysosporium (MTCC-787) and their antibacterial activity against human pathogenic bacteria. Microb Pathog. 2018 Apr;117:68–72.
- 29. GovinDaraju L, Gurunathan D. Effectiveness of Chewable Tooth Brush in Children-A Prospective Clinical Study. J Clin Diagn Res. 2017;11(3):ZC31.
- Vijayakumar Jain S, Muthusekhar MR, Baig MF, Senthilnathan P, Loganathan S, Abdul Wahab PU, et al. Evaluation of Three-Dimensional Changes in Pharyngeal Airway Following Isolated Lefort One Osteotomy for the Correction of Vertical Maxillary Excess: A Prospective Study. J Maxillofac Oral Surg. 2019 Mar;18(1):139–46.
- 31. Osborne-Smith KL, Burke FJT, Wilson NHF. The aetiology of the non-carious cervical lesion. Int Dent J. 1999;49(3):139–43.
- 32. Spranger H. Investigation into the genesis of angular lesions at the cervical region of teeth. Quintessence Int. 1995 Feb;26(2):149–54.
- 33. Aw TC, Lepe X, Johnson GH, Mancl L. Characteristics of noncarious cervical lesions: a clinical investigation. J Am Dent Assoc. 2002 Jun;133(6):725–33.
- 34. Tomasik M. Analysis of etiological factors involved in noncarious cervical lesions. In: Annales Academiae Medicae Stetinensis. 2006. p. 125–36.
- 35. Pintado MR, Delong R, Ko CC, Sakaguchi RL, Douglas WH. Correlation of noncarious cervical lesion size and occlusal wear in a single adult over a 14-year time span. J Prosthet Dent. 2000 Oct;84(4):436–43.
- 36. Shetty SM, Shetty RG, Mattigatti S, Managoli NA, Rairam SG, Patil AM. No carious cervical lesions: abfraction. J Int Oral Health. 2013 Oct;5(5):143–6.
- 37. Grippo JO. Abfractions: a new classification of hard tissue lesions of teeth. J Esthet Dent. 1991 Jan;3(1):14–9.

- Ceruti P, Menicucci G, Mariani GD, Pittoni D, Gassino G. Non carious cervical lesions. A review. Minerva Stomatol. 2006 Jan;55(1-2):43–57.
- 39. Khera SC, Goel VK, Chen RC, Gurusami SA. A three-dimensional finite element model. Oper Dent. 1988 Summer;13(3):128–37.
- 40. Palamara D, Palamara JE, Tyas MJ, Messer HH. Strain patterns in cervical enamel of teeth subjected to occlusal loading. Dent Mater. 2000 Nov;16(6):412–9.
- 41. Vijayashree Priyadharsini J. In silico validation of the non-antibiotic drugs acetaminophen and ibuprofen as antibacterial agents against red complex pathogens. J Periodontol. 2019 Dec;90(12):1441–8.
- Pc J, Marimuthu T, Devadoss P. Prevalence and measurement of anterior loop of the mandibular canal using CBCT: A cross sectional study. Clin Implant Dent Relat Res [Internet]. 2018; Available from: https://europepmc.org/article/med/29624863
- Ramesh A, Varghese S, Jayakumar ND, Malaiappan S. Comparative estimation of sulfiredoxin levels between chronic periodontitis and healthy patients - A case-control study. J Periodontol. 2018 Oct;89(10):1241–8.
- 44. Ramadurai N, Gurunathan D, Samuel AV, Subramanian E, Rodrigues SJL. Effectiveness of 2% Articaine as an anesthetic agent in children: randomized controlled trial. Clin Oral Investig. 2019 Sep;23(9):3543–50.
- 45. Sridharan G, Ramani P, Patankar S, Vijayaraghavan R. Evaluation of salivary metabolomics in oral leukoplakia and oral squamous cell carcinoma. J Oral Pathol Med. 2019 Apr;48(4):299–306.
- 46. Ezhilarasan D, Apoorva VS, Ashok Vardhan N. Syzygium cumini extract induced reactive oxygen speciesmediated apoptosis in human oral squamous carcinoma cells. J Oral Pathol Med. 2019 Feb;48(2):115–21.
- Mathew MG, Samuel SR, Soni AJ, Roopa KB. Evaluation of adhesion of Streptococcus mutans, plaque accumulation on zirconia and stainless steel crowns, and surrounding gingival inflammation in primary molars: Randomized controlled trial. Clin Oral Investig. 2020;1–6.
- 48. Samuel SR. Can 5-year-olds sensibly self-report the impact of developmental enamel defects on their quality of life? Int J Paediatr Dent. 2021 Mar;31(2):285–6.
- R H, Hannah R, Ramani P, Ramanathan A, R JM, Gheena S, et al. CYP2 C9 polymorphism among patients with oral squamous cell carcinoma and its role in altering the metabolism of benzo[a]pyrene [Internet]. Vol. 130, Oral Surgery, Oral Medicine, Oral Pathology and Oral Radiology. 2020. p. 306–12. Available from: http://dx.doi.org/10.1016/j.oooo.2020.06.021
- 50. Chandrasekar R, Chandrasekhar S, Sundari KKS, Ravi P. Development and validation of a formula for objective assessment of cervical vertebral bone age. Prog Orthod. 2020 Oct 12;21(1):38.
- 51. Vijayashree Priyadharsini J, Smiline Girija AS, Paramasivam A. In silico analysis of virulence genes in an emerging dental pathogen A. baumannii and related species. Arch Oral Biol. 2018 Oct;94:93–8.

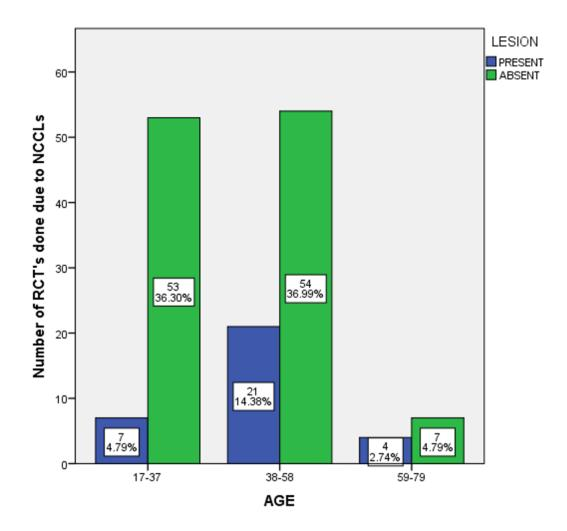

Graph 1: This graph represents the association between the age and the number of root canal therapies done due non carious cervical lesions . X axis represents the age and Y axis represents the no of RCT's done due to NCCLs. Blue represents RCTs done due to NCCLs and green represents RCTs done without NCCLs. Graph 1 shows that the most common affected age group is 17-37 years, followed by 38-58 years and 59-79 years. Pearson's Chi square p value 0.036(<0.05) hence statistically significant.

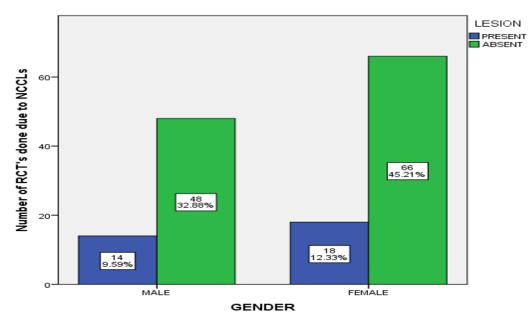

Table 2: This graph represents the association between the gender and the number of root canal therapies done due to non carious cervical lesions. X axis represents the gender and Y axis represents the number of RCT's done due to NCCLs. Blue represents RCTs done due to NCCLs and green represents RCTs done without NCCLs. Graph 2 shows females were mostly affected than males.Pearson 's Chi square p value 0.868(>0.05) hence not significant.

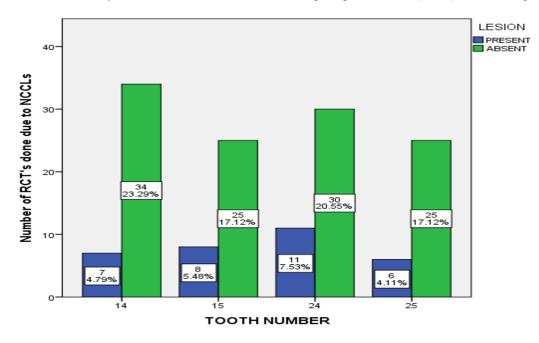

Graph 3 : This graph shows the correlation of tooth number and the number of root canal treatment done due to noncarious cervical lesions.. X axis represents the tooth number and Y axis refers to the no of RCT's done due to NCCLs. Blue represents RCTs done due to NCCLs and green represents RCTs done without NCCLs. Graph 3 shows that teeth number 14 is the mostly affected one followed by 24. Pearson's Chi square p value 0.714(>0.05) hence not significant.