Turkish Online Journal of Qualitative Inquiry (TOJQI) Volume 12, Issue 5, June 2021: 1850- 1858

Association of Periapical Lesions and non vital anteriors- an institution based study

Suhas Manoharan

Saveetha Dental College. Saveetha institute of Medical and Technical sciences, Saveetha University, Chennai, India suhaas97@gmail.com

Surendar Sugumaran

Senior lecturer, Department of Conservative dentistry Saveetha dental College and Hospitals, Saveetha Institute of medical and technical sciences, (SIMATS) Saveetha university, Chennai, India

surendars.sdc@saveetha.com

Aravind kumar S

Professor and Head, Department of Orthodontics Saveetha dental College and Hospitals, Saveetha Institute of medical and technical sciences, (SIMATS) Saveetha university, Chennai, India aravindkumar@saveetha.com

ABSTRACT

Periapical lesions may be due to periapical abscess, granuloma or a cyst. Seen only on radiograph as radiolucency, root canal treatment is established as the first choice of treatment. Periapical lesion usually found at the apices of nonvital teeth as periapical granuloma, abscess or radicular cyst. The treatment and prognosis may differ according to the lesion present. This study was aimed to establish an association between periapical lesions associated with non vital teeth and its management . A retrospective study was done based on data analysed from 86000 patients records collected in a dental outpatient department. Excel tabulation was done and the results obtained from SPSS version 20. Statistical test performed was the chi square test. From the total patient data of 138 patients were studied and prevalence of periapical lesion was assessed .Out of which periapical lesion was present in 40.1% of the cases, in which only 2.2% required surgical method of treatment. Within the limits of study, It can be concluded that surgical methods of treatment to be done only if there is a persistent lesion after primary endodontic therapy. Its proven that non vital teeth without lesions are treated non surgically with high success rates and is statistically significant (p<0.05). Hence, a routine root canal treatment can always be resorted to before attempting any surgical approach. Regular follow up is required to assess healing of lesion.

Keywords

Endodontics; Lesion; Non Vital teeth; Periapical Surgery.

Introduction

The pulp and periapical tissues are in close contact to each which facilitate easy passage of pathogens to periapical or periradicular areas leading to granulomas or abscess. (1)Dental caries or trauma may initiate such diseases. Ramachandran et al(2) concluded that, out of all periapical lesions 50% where are granulomas, 15% cysts and 35%

abscess. The prevalence of periapical cysts in arteries is 42%(3,4). There are two types of cysts: true cysts and pocket cysts (5) True cysts usually need surgical intervention or retreatment procedure, as they do not heel simultaneously. (6) Studies have also shown large periapical lesion to heal simultaneously. (7,8) Periapical lesions are a common pathology of the alveolar bone, it occurs in relation to surrounding tissues around the apex of the tooth, periodontium and the alveolar bone. (9–11). Periapical lesions are formed as a result of prolonged pulpal inflammation or pulpal necrosis (12). In some cases such as a neoplasm, a periapical lesion can be formed without any pulpal involvement (13). After pulp necrosis occurs, proliferation and colonization of microbes occurs in the root canal. (14), These microorganisms release inflammatory mediators and toxins that start an inflammatory response in tissues surrounding the apex of the tooth, (12). This leads to activation followed by proliferation of epithelial cell rests which gradually enlarge and lead to bone resorption. (9) Further proliferation may lead to formation of periapical granulomas or cysts. (15)

Root canal microbial flora plays an important role in development and maintenance of a periapical lesion. Complete removal of such bacteria is a vital factor in success of endodontic treatment used widely to treat non vital teeth with periapical lesions(16). Apart from root canal treatment decompression technique, aspiration and irrigation technique, lesion sterilization and repair therapy and apexum procedure(17,18). As a consequence of the the complex root canal anatomy, root canal medications such as calcium hydroxide are used in adjunct with mechanical preparation and instrumentation. Ultimately, the goal of any dental treatment is to restore health and function of teeth and in particular endodontics deals primarily with non surgical mode of treatment to achieve this. All periapical lesions should be treated primarily by non surgical endodontic therapy and surgical method of treatment to be preferred only in cases of failed non surgical techniques. Recent advancement, root canal medicaments and technique has improved the overall quality of work done and decreased the need for any surgical intervention. (16,17)

Such studies reported almost 90% success rate however certain study still believe periapical lesion frequently requires retreatment and the success rate to be around 30%.(18–21).Previously numerous clinical trials(22–25)literature reviews(26–31) public awareness studies(32,33) and in-vitro studies(34–36) over the past 5 years have been done on various areas of interest such root canal medicaments, management of non vital teeth and endodontic management techniques. However,There are no significant studies comparing incidence of periapical lesions and not vital teeth. This study aims to establish an association between periapical lesions associated with non vital teeth and its management.

Material and methods

Study design and setting:

The study setting is university based study. A retrospective study was conducted on 49188patients in a hospital setting among which 137 patients were selected based on the inclusion and exclusion criteria. However, the drawback of this study is that there were geographic limitations and the people involved in the study were from an isolated population and belonged to the same ethnic group. The internal validity of the study was carried out by analysing the age and gender of patients who reported with non vital anteriors.. The external validity was determined by the type of treatment done.

The inclusion criteria was all patients who reported with non vital anteriors. The exclusion criteria was any incomplete data that wasn't recorded properly. The patient records were reviewed and analysed between June 2019 and March 2020. All available data was included in the study to minimise sampling bias. Patients of all age groups were included in this study. Collected data was cross verified using photos and case sheets. Data collected was then tabulated in Exclusion criteria as incomplete data. Inclusion criteria consisted of all patients with non vital anteriors. All data was collected and tabulated methodically using MS Excel.

Statistical Analysis

After tabulation using MS Excel, the data was exported to IBM SPSS software [Version 20: IBM

Corporation NY USA] for statistical analysis. Descriptive statistics was done to calculate the gender correlation with periapical lesions due to non vital teeth. The dependent variable was non vital anterior teeth. The independent variable was type of treatment associated with non vital teeth and presence of periapical lesion Pearson chi square test was done to statistically analyze the data and assess the incidence of retreatment in cases of non vital teeth associated with periapical lesions. Pearson chi square test was used to identify any significant level of variation of association the significance level was set at 0.05

Ethical Approval

The ethical approval for the retrospective study was obtained from the institutional ethics board. Ethical approval number: SDC/SIHEC/2020/DIASDATA/0619-0320.

Results

A total of 137 patients with non vital anteriors were selected for the study. 59.85% of the patients reporting with non vital anteriors, associated periapical lesion was absent and in 40.15% a periapical lesion was present (Figure 1). Figure 2 shows non surgical treatment to be successful in treating patients with non vital anteriors in the absence of a periapical lesion(59.85%). 2.19% of cases required surgical intervention in cases of a periapical lesion associated with non vital anteriors. From the Table 1 we observed that there is a significant success in treating non vital teeth not associated with periapical lesions with regular endodontic therapy.p value - 0.032 (p<0.05) . Hence, data collected is statistically significant. [IBM SPSS software Version 20: IBM Corporation NY USA]. Root canal therapy proved to be highly successful in treating non vital anteriors and only few cases required further surgical intervention due to persistent lesion.

Discussion

From the study it is evident that 28% of males and 11.7 % of females had periapical lesions associated with non vital teeth.it was seen that regular endodontic therapy showed a lot of success (98%). Only in 2.2 % of cases show persistent lesions and retreatment was required. (Figure I) (37) showed a success rate of 75% in endodontically treated teeth. In the current study, most treatments were multi-visit. Studies suggest there is a significant difference between single and multiple visit endodontics. There is also a lot of literature that advocate the benefits of multi-visit RCT, involving intracanal medicaments such as calcium hydroxide. (38–40),

Many destructive lesions that cause bone resorption closely look like common lesions treated endodontically. Some of these non endodontic lesions involve, central fibroma, central giant cell lesions, central hemangioma, ameloblastoma, fibrous dysplasia, metastatic neoplasms and inflammatory bone diseases. (41,42) These teeth linked with non endodontic lesions usually give a vital response to various pulp testing methods. It is absolutely essential that the practitioner arrives at the correct diagnosis to avoid unnecessary treatment of vital healthy teeth. Primary goal of endodontics being a non surgical method of treatment in case of persistent lesion surgical method of treatment can be considered. Surgical mode of retreatment depends on various factors.

In case of close proximity to vital structures, injury to blood vessels or nerves may occur. Patient age also has to be taken into consideration,(41) Old age patients can't tolerate surgical procedures. Increased healing time, Post operative pain and discomfort are the major drawbacks for surgical treatment such periapical surgery.(43) However, calcified canals, broken instruments or ledges can lead to poor access to the apical formanen. In such cases periapical surgery can be in need.(44)

Success of treatment also depends upon the size of lesion however no significant correlation was established. alişkan stated that in approximately 70% of cases with periapical lesion, the healing was apparent within 2 years of treatment. 10 In some cases, the teeth that were obturated after 6 months and were further followed up for next 18 months. After which complete healing of the lesion was seen(45). Weiger et al (3) showed small lesions (<5mm) had better outcomes than larger one.

Management of Periapical lesions are primarily by non surgical methods. Conventional root canal therapy is the first choice of therapy. Various other techniques can also be used such as the decompression technique in which a drain is placed into the lesion followed by periodic maintenance and irrigation for periods of time(46), Active non surgical decompression where a Endo-eze vacuum system is used to form a negative pressure, which aids in the decompression of periapical lesions commonly associated with non vital teeth, (47) Lesion Sterilization and Tissue Repair therapy which makes use of a triple antibiotic paste comprised of ciprofloxacin, metronidazole and minocycline (48,49) and apexum procedure which involves the use of two sequential rotary instruments, the Apexum NiTi Ablator and Apexum PGA Ablator. Using which the periapical tissues are accessed and upon low speed rotation the periapical tissues are minced and removed. This followed by washing out the minced tissues. Surgical endodontics is resorted to in cases of failed non surgical methods of treatment of periapical lesions (50). High success rates over 80% (51) have been reported due to efficient modern surgical techniques, instruments for microsurgery, ultrasonic instruments ,magnification devices and high quality root end filling materials .(52) Biodentine and MTA are commonly used root end materials .In periapical surgery access is gained to the area affected, to evaluate and assess the root canal properties and strength.

Peters et al(53). showed a success rate of about 75% in 115 teeth with periapical lesion; 20% lower than the patients who reported without periapical lesions. Abundant studies have been done that show gender and age to not significantly affect primary endodontic treatment. (19,38,53).

Repair of periradicular tissue post endodontic therapy is complex process that involves bone, periodontal ligament and cementum regeneration. Lesion present in anterior portion of both maxilla and mandible show easy and fast healing as both the buccal and lingual plates are closer than in the posteriors. (54)

The benefits of nonsurgically treating patients with huge periapical radiolucencies is that the mental stress the patient has to undergo is less thereby ensuring a more comfortable patient experience. The periapical tissues are richly innervated with blood and capillary supply, lymphatic supply, and plenty of undifferentiated cells. All these structures are associated with the inflammation and tissue repair. Along these lines, the ability of periapical tissues to possibly recuperate is fairly high and treatment of periapical lesions ought to be coordinated toward just elimination of the major etiological factors.(55) The findings of the study is consistent with general consensus that simple endodontic therapy was successful in treating periapical lesions irrespective of patient age,gender or lesion size and only a small percentage of cases needed retreatment like periradicular surgery. A Larger study on a more diverse population can provide better results. The study was done in an institution hence the study population was limited to a certain ethnic group. Previously our team has a rich experience in working on various research projects across multiple disciplines The (56–58)(59–70)

Conclusion

Within the limits of study, It can be concluded that surgical methods of treatment to be done only if there is a persistent lesion after primary endodontic therapy. Its proven that non vital teeth without lesions are treated non surgically with high success rates and is statistically significant (p<0.05). Hence, a routine root canal treatment can always be resorted to before attempting any surgical approach. Regular follow up is required to assess healing of lesion.

Limitations:

The study is performed in a different etinic group of people which might alter the overall consensus with the previous studies and also the study can be conducted only among patients who report with non vital anteriors thus not generalised to all patients.

Future scope:

The study can provide more efficient clinical diagnosis and treatment planning in order to improve the quality care provided to patients.

CONFLICT OF INTEREST: The authors have no conflict of interest.

AUTHOR CONTRIBUTIONS

Suhas Manoharan carried out the retrospective study, planning the study design, collection and analysis of data and drafted the manuscript. Surendar Sugumaran and Aravind Kumar S aided in conception of the topic, supervision and appraisal of the manuscript.

ACKNOWLEDGEMENT

The study was supported by Saveetha Dental College and Hospitals who provided insights and expertise that greatly assisted the study.

References

- 1. Ramachandran Nair PN, Pajarola G, Schroeder HE. Types and incidence of human periapical lesions obtained with extracted teeth. Oral Surgery, Oral Medicine, Oral Pathology, Oral Radiology, and Endodontology. 1996 Jan 1;81(1):93–102.
- Nair PNR, Ramachandran Nair PN, Pajarola G, Schroeder HE. Types and incidence of human periapical lesions obtained with extracted teeth [Internet]. Vol. 81, Oral Surgery, Oral Medicine, Oral Pathology, Oral Radiology, and Endodontology. 1996. p. 93–102. Available from: http://dx.doi.org/10.1016/s1079-2104(96)80156-9
- 3. Weiger R, Rosendahl R, Löst C. Influence of calcium hydroxide intracanal dressings on the prognosis of teeth with endodontically induced periapical lesions. Int Endod J. 2000 May;33(3):219–26.
- 4. Saatchi M. Healing of large periapical lesion: A non-surgical endodontic treatment approach. Aust Endod J.

- 2007;33(3):136-40.
- 5. Leonardo MR, Silveira FF, Silva LAB da, Tanomaru Filho M, Utrilla LS. Calcium hydroxide root canal dressing. Histopathological evaluation of periapical repair at different time periods. Braz Dent J. 2002;13(1):17–22.
- 6. Roda RS, Gettleman BH. Nonsurgical Retreatment [Internet]. Cohen's Pathways of the Pulp. 2011. p. 890–952. Available from: http://dx.doi.org/10.1016/b978-0-323-06489-7.00025-4
- 7. Mathur P, Mathur S. Preparation of the Root Canal System [Internet]. Handbook of Clinical Endodontics. 2008. p. 86–86. Available from: http://dx.doi.org/10.5005/jp/books/10340_12
- 8. Kartal N, Yanikoğlu FC. Root canal morphology of mandibular incisors. J Endod. 1992 Nov;18(11):562-4.
- 9. Abbott PV. Classification, diagnosis and clinical manifestations of apical periodontitis. Endodontic Topics. 2004 Jul;8(1):36–54.
- 10. Cotti E, Campisi G. Advanced radiographic techniques for the detection of lesions in bone. Endodontic Topics. 2004 Mar;7(1):52–72.
- 11. Peters E, Lau M. Histopathologic examination to confirm diagnosis of periapical lesions: a review. J Can Dent Assoc. 2003 Oct;69(9):598–600.
- 12. Soares JA, Leonardo MR, da Silva LAB, Tanomaru Filho M, Ito IY. Histomicrobiologic aspects of the root canal system and periapical lesions in dogs' teeth after rotary instrumentation and intracanal dressing with Ca(OH)2 pastes. J Appl Oral Sci. 2006 Oct;14(5):355–64.
- 13. Abbott PV. Unusual periapical pathosis--adenoid cystic carcinoma. Aust Endod J. 2001 Aug;27(2):73-5.
- 14. Love RM. Bacterial penetration of the root canal of intact incisor teeth after a simulated traumatic injury. Endod Dent Traumatol. 1996 Dec;12(6):289–93.
- 15. Lin LM, Huang GT-J, Rosenberg PA. Proliferation of epithelial cell rests, formation of apical cysts, and regression of apical cysts after periapical wound healing. J Endod. 2007 Aug;33(8):908–16.
- 16. Sundqvist G. Taxonomy, ecology, and pathogenicity of the root canal flora. Oral Surg Oral Med Oral Pathol. 1994 Oct;78(4):522–30.
- 17. Soares JA. Microflora of the root canal associated with chronic periapical lesions and its clinical significance. Jornal Brasileiro de Endo/Perio. 2002;3:106–17.
- 18. Calişkan MK, Sen BH. Endodontic treatment of teeth with apical periodontitis using calcium hydroxide: a long-term study. Endod Dent Traumatol. 1996 Oct;12(5):215–21.
- 19. Sundqvist G, Figdor D, Persson S, Sjögren U. Microbiologic analysis of teeth with failed endodontic treatment and the outcome of conservative re-treatment. Oral Surg Oral Med Oral Pathol Oral Radiol Endod. 1998 Jan;85(1):86–93.
- 20. Rocha MJC. Estudo microscopic e imunocitoquimico dos cistos periodontais apicais de dentes tratados ou nao endodonticamente. PhD thesis, Universidade de Sao Paulo, Bauru; 152 (in Portuguese). 1991;
- 21. Soares JA, Queiroz CES. Periapical pathogenesis-Clinical and radiographic aspects, and treatment for the bone and root resorption of endodontic origin. Jornal Brasileiro de Endo/Perio. 2001;21:124–35.
- 22. Ramamoorthi S, Nivedhitha MS, Divyanand MJ. Comparative evaluation of postoperative pain after using endodontic needle and EndoActivator during root canal irrigation: A randomised controlled trial [Internet]. Vol. 41, Australian Endodontic Journal. 2015. p. 78–87. Available from: http://dx.doi.org/10.1111/aej.12076
- Nasim I, Hussainy S, Thomas T, Ranjan M. Clinical performance of resin-modified glass ionomer cement, flowable composite, and polyacid-modified resin composite in noncarious cervical lesions: One-year followup [Internet]. Vol. 21, Journal of Conservative Dentistry. 2018. p. 510. Available from: http://dx.doi.org/10.4103/jcd.jcd_51_18
- 24. Janani K, Palanivelu A, Sandhya R. Diagnostic accuracy of dental pulse oximeter with customized sensor holder, thermal test and electric pulp test for the evaluation of pulp vitality: an in vivo study. Brazilian Dental Science. 2020;23(1):8.
- 25. Teja KV, Ramesh S, Priya V. Regulation of matrix metalloproteinase-3 gene expression in inflammation: A molecular study. J Conserv Dent. 2018 Nov;21(6):592–6.
- 26. Rajakeerthi R, Ms N. Natural Product as the Storage medium for an avulsed tooth--A Systematic Review. Cumhuriyet Dental Journal. 2019;22(2):249–56.
- 27. Kumar D, Antony S. Calcified Canal and Negotiation-A Review. Research Journal of Pharmacy and Technology. 2018;11(8):3727–30.
- 28. Ravinthar K, Others. Recent Advancements in Laminates and Veneers in Dentistry. Research Journal of Pharmacy and Technology. 2018;11(2):785–7.
- 29. Noor S, Others. Chlorhexidine: Its properties and effects. Research Journal of Pharmacy and Technology. 2016;9(10):1755–60.

- 30. Teja KV, Ramesh S. Shape optimal and clean more. Saudi Endodontic Journal. 2019 Sep 1;9(3):235.
- 31. Nandakumar M, Nasim I. Comparative evaluation of grape seed and cranberry extracts in preventing enamel erosion: An optical emission spectrometric analysis. J Conserv Dent. 2018 Sep;21(5):516–20.
- 32. Jose J, Subbaiyan H. Different Treatment Modalities followed by Dental Practitioners for Ellis Class 2 Fracture–A Questionnaire-based Survey. Open Dent J [Internet]. 2020; Available from: https://opendentistryjournal.com/VOLUME/14/PAGE/59/FULLTEXT/
- 33. Manohar M, Sharma S. A survey of the knowledge, attitude, and awareness about the principal choice of intracanal medicaments among the general dental practitioners and nonendodontic specialists [Internet]. Vol. 29, Indian Journal of Dental Research. 2018. p. 716. Available from: http://dx.doi.org/10.4103/ijdr.ijdr_716_16
- 34. Ramanathan S, Solete P. Cone-beam Computed Tomography Evaluation of Root Canal Preparation using Various Rotary Instruments: An in vitro Study. J Contemp Dent Pract. 2015 Nov 1;16(11):869–72.
- 35. Siddique R, Sureshbabu NM, Somasundaram J, Jacob B, Selvam D. Qualitative and quantitative analysis of precipitate formation following interaction of chlorhexidine with sodium hypochlorite, neem, and tulsi. J Conserv Dent. 2019 Jan;22(1):40–7.
- 36. Rajendran R, Kunjusankaran RN, Sandhya R, Anilkumar A, Santhosh R, Patil SR. Comparative Evaluation of Remineralizing Potential of a Paste Containing Bioactive Glass and a Topical Cream Containing Casein Phosphopeptide-Amorphous Calcium Phosphate: An in Vitro Study [Internet]. Vol. 19, Pesquisa Brasileira em Odontopediatria e Clínica Integrada. 2019. p. 1–10. Available from: http://dx.doi.org/10.4034/pboci.2019.191.61
- 37. Peters OA, Barbakow F, Peters CI. An analysis of endodontic treatment with three nickel-titanium rotary root canal preparation techniques. Int Endod J. 2004;37(12):849–59.
- 38. Sjögren U, Hägglund B, Sundqvist G, Wing K. Factors affecting the long-term results of endodontic treatment [Internet]. Vol. 16, Journal of Endodontics. 1990. p. 498–504. Available from: http://dx.doi.org/10.1016/s0099-2399(07)80180-4
- 39. Sjögren U, Figdor D, Persson S, Sundqvist G. Influence of infection at the time of root filling on the outcome of endodontic treatment of teeth with apical periodontitis. Int Endod J. 1997 Sep;30(5):297–306.
- 40. Soares JA, Brito-Júnior M, Silveira FF, Nunes E, Santos SMC. Favorable response of an extensive periapical lesion to root canal treatment. J Oral Sci. 2008 Mar;50(1):107–11.
- 41. Morse DR, Bhambhani SM. A dentist's dilemma: nonsurgical endodontic therapy or periapical surgery for teeth with apparent pulpal pathosis and an associated periapical radiolucent lesion. Oral Surg Oral Med Oral Pathol. 1990 Sep;70(3):333–40.
- 42. Wood NK, Goaz PW, Jacobs MC. Periapical radiolucencies. Differential Diagnosis of Oral and Maxillofacial Lesions. 1997;5:266–7.
- 43. Metzger Z, Huber R, Slavescu D, Dragomirescu D, Tobis I, Better H. Healing kinetics of periapical lesions enhanced by the apexum procedure: a clinical trial. J Endod. 2009 Feb;35(2):153–9.
- 44. Moiseiwitsch JR, Trope M. Nonsurgical root canal therapy treatment with apparent indications for root-end surgery. Oral Surg Oral Med Oral Pathol Oral Radiol Endod. 1998 Sep;86(3):335–40.
- 45. Fernandes M, de Ataide I. Nonsurgical management of periapical lesions. J Conserv Dent. 2010 Oct;13(4):240–5.
- 46. Loushine RJ, Weller RN, Bellizzi R, Kulild JC. A 2-day decompression: a case report of a maxillary first molar. J Endod. 1991 Feb;17(2):85–7.
- 47. Mejia JL, Donado JE, Basrani B. Active nonsurgical decompression of large periapical lesions--3 case reports. J Can Dent Assoc. 2004;70(10):691–4.
- 48. Sato I, Ando-Kurihara N, Kota K, Iwaku M, Hoshino E. Sterilization of infected root-canal dentine by topical application of a mixture of ciprofloxacin, metronidazole and minocycline in situ [Internet]. Vol. 29, International Endodontic Journal. 1996. p. 118–24. Available from: http://dx.doi.org/10.1111/j.1365-2591.1996.tb01172.x
- 49. HOSHINO, E. LSTR 3Mix-MP method-Better and efficient clinical procedures of Lesion Sterilization and Tissue Repair (LSTR) therapy. Dent Rev. 1998;666:57–106.
- 50. Metzger Z, Huber R, Tobis I, Better H. Enhancement of healing kinetics of periapical lesions in dogs by the Apexum procedure. J Endod. 2009 Jan;35(1):40–5.
- 51. Pawar AM, Kokate SR, Shah RA. Management of a large periapical lesion using BiodentineTM as retrograde restoration with eighteen months evident follow up. J Conserv Dent. 2013;16(6):573.
- 52. Maddalone M, Gagliani M. Periapical endodontic surgery: a 3-year follow-up study. Int Endod J. 2003 Mar;36(3):193–8.

- 53. Peters LB, Wesselink PR. Periapical healing of endodontically treated teeth in one and two visits obturated in the presence or absence of detectable microorganisms. Int Endod J. 2002 Aug;35(8):660–7.
- 54. Murphy WK, Kaugars GE, Collett WK, Dodds RN. Healing of periapical radiolucencies after nonsurgical endodontic therapy. Oral Surg Oral Med Oral Pathol. 1991 May;71(5):620–4.
- 55. Sood N, Maheshwari N, Gothi R, Sood N. Treatment of Large Periapical Cyst Like Lesion: A Noninvasive Approach: A Report of Two Cases. Int J Clin Pediatr Dent. 2015 May;8(2):133–7.
- 56. Hafeez N, Others. Accessory foramen in the middle cranial fossa. Research Journal of Pharmacy and Technology. 2016;9(11):1880.
- 57. Krishnan RP, Ramani P, Sherlin HJ, Sukumaran G, Ramasubramanian A, Jayaraj G, et al. Surgical Specimen Handover from Operation Theater to Laboratory: A Survey. Ann Maxillofac Surg. 2018 Jul;8(2):234–8.
- 58. Somasundaram S, Ravi K, Rajapandian K, Gurunathan D. Fluoride content of bottled drinking water in Chennai, Tamilnadu. J Clin Diagn Res. 2015;9(10):ZC32.
- 59. Felicita AS, Sumathi Felicita A. Orthodontic extrusion of Ellis Class VIII fracture of maxillary lateral incisor The sling shot method [Internet]. Vol. 30, The Saudi Dental Journal. 2018. p. 265–9. Available from: http://dx.doi.org/10.1016/j.sdentj.2018.05.001
- 60. Kumar S, Rahman R. Knowledge, awareness, and practices regarding biomedical waste management among undergraduate dental students. Asian J Pharm Clin Res. 2017 Aug 1;10(8):341.
- 61. Gurunathan D, Shanmugaavel AK. Dental neglect among children in Chennai. J Indian Soc Pedod Prev Dent. 2016 Oct 1;34(4):364.
- 62. Sneha S, Others. Knowledge and awareness regarding antibiotic prophylaxis for infective endocarditis among undergraduate dental students. Asian Journal of Pharmaceutical and Clinical Research. 2016;154–9.
- 63. Dhinesh B, Isaac JoshuaRamesh Lalvani J, Parthasarathy M, Annamalai K. An assessment on performance, emission and combustion characteristics of single cylinder diesel engine powered by Cymbopogon flexuosus biofuel. Energy Convers Manage. 2016 Jun 1;117:466–74.
- 64. Choudhari S, Thenmozhi MS. Occurrence and Importance of Posterior Condylar Foramen. Laterality. 2016;8:11–43.
- 65. Paramasivam A, Vijayashree Priyadharsini J, Raghunandhakumar S. N6-adenosine methylation (m6A): a promising new molecular target in hypertension and cardiovascular diseases. Hypertens Res. 2020 Feb;43(2):153–4.
- 66. Wu F, Zhu J, Li G, Wang J, Veeraraghavan VP, Krishna Mohan S, et al. Biologically synthesized green gold nanoparticles from Siberian ginseng induce growth-inhibitory effect on melanoma cells (B16). Artif Cells Nanomed Biotechnol. 2019 Dec;47(1):3297–305.
- 67. Palati S, Ramani P, Shrelin H, Sukumaran G, Ramasubramanian A, Don KR, et al. Knowledge, Attitude and practice survey on the perspective of oral lesions and dental health in geriatric patients residing in old age homes [Internet]. Vol. 31, Indian Journal of Dental Research. 2020. p. 22. Available from: http://dx.doi.org/10.4103/ijdr.ijdr.jdr_195_18
- 68. Saravanan M, Arokiyaraj S, Lakshmi T, Pugazhendhi A. Synthesis of silver nanoparticles from Phenerochaete chrysosporium (MTCC-787) and their antibacterial activity against human pathogenic bacteria. Microb Pathog. 2018 Apr;117:68–72.
- 69. GovinDaraju L, Gurunathan D. Effectiveness of Chewable Tooth Brush in Children-A Prospective Clinical Study. J Clin Diagn Res. 2017;11(3):ZC31.
- 70. Vijayakumar Jain S, Muthusekhar MR, Baig MF, Senthilnathan P, Loganathan S, Abdul Wahab PU, et al. Evaluation of Three-Dimensional Changes in Pharyngeal Airway Following Isolated Lefort One Osteotomy for the Correction of Vertical Maxillary Excess: A Prospective Study. J Maxillofac Oral Surg. 2019 Mar;18(1):139–46.

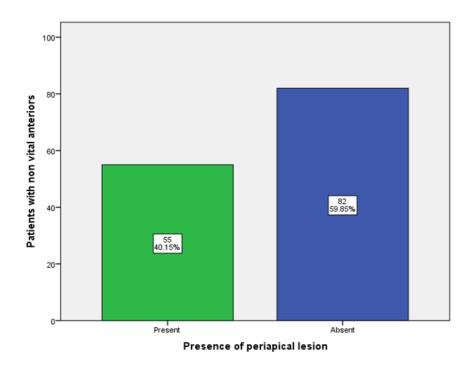

Figure 1: Bar chart depicting the distribution of periapical lesion in patients with non vital anteriors. X axis depicts the presence of periapical lesion. Y axis represents the patients with non vital anteriors. The graph shows that in 59.85% of the patients reporting with non vital anteriors, associated periapical lesion was absent(Blue) and in 40.15% a periapical lesion was present (Green).

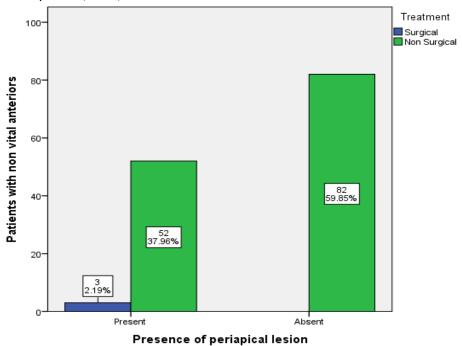

Figure 2. Bar graph depicting the association of type of treatment done and the periapical lesion. X axis denotes presence of periapical lesion and Y axis denotes number of patients with non vital anterior. Chi-square test, p value - 0.032 (p<0.05) shows statistical significance with only 2.19% of cases required surgical intervention(Blue).

	Value	df	Asymp. Sig. (2-sided)	Exact Sig. (2-sided)	Exact Sig. (1-sided)
Pearson Chi-Square	4.573ª	1	.032		
Continuity Correction ^b	2.381	1	.123		
Likelihood Ratio	5.576	1	.018		
Fisher's Exact Test				.063	.063
N of Valid Cases	137				

Table 1. Table showing association of type of treatment done in cases of non vital anteriors done using Pearson's Chi square test.p value - 0.032 (p<0.05). Hence, data collected is statistically significant. [IBM SPSS software Version 20: IBM Corporation NY USA]. Root canal therapy proved to be highly successful in treating non vital anteriors and only few cases required further surgical intervention due to persistent lesion.