Turkish Online Journal of Qualitative Inquiry (TOJQI) Volume 12, Issue 10, October 2021: 3802-3813

# ACCURACY VALUES OF CONE-BEAM COMPUTED TOMOGRAPHIC IMAGING AND PERIAPICAL RADIOGRAPHS REGARDING APICAL PERIODONTITIS: A SYSTEMATIC REVIEW AND META-ANALYSIS

Ali Salehi<sup>1</sup>, Paniz Ranji<sup>2\*</sup>, Foozie Zahedi<sup>3</sup>, Fateme Aghaee<sup>4</sup>

<sup>1</sup>Oral and Maxillofacial Radiologist, Tehran, Iran.

<sup>2</sup>Department of Oral and Maxillofacial Radiology, School of Dentistry, Tehran University of Medical Sciences, Tehran, Iran.

<sup>3</sup>Department of Oral and Maxillofacial Radiology, Dental School, Hamadan University of Medical Sciences, Hamadan, Iran.

<sup>4</sup>Postgraduate Student, Department of Oral and Maxillofacial Radiology, Faculty of Dentistry, Babol University of Medical Sciences, Babol, Iran.

#### Abstract :

The present study seeks to examine newer studies over the past decade because with advances in science and technology, changes in radiographs have occurred. Therefore the aim of current study was evaluate accuracy values of Cone-beam Computed Tomographic Imaging and Periapical Radiographs on discrimination of Apical Periodontitis.

**Keywords:** Accuracy values, Cone-beam Computed Tomographic, Periapical Radiographs, Apic **Introduction** 

Apical periodontitis is a chronic inflammatory disorder of periradicular tissues caused by a etiological agents of endodontic origin(1). Periapical bone resorption is mainly induced by inflammation resulting from an infected root canal. However, chemical and physical stimuli can also cause periapical bone resorption and prevents the spread of infection and appears on radiolucent radiographs (2, 3). AP is usually asymptomatic and can usually be diagnosed during a routine radiographic examination(4). For early detection of AP, radiography is very important, over time, the use of periapical and panoramic radiographs for early detection of AP have been considered(5). These two methods have inherent limitations, including the placement and distortion of important structures that usually hide lesions(6). As a result, lesions in cancellous bone cannot be detected with these two radiographic techniques (7). Therefore, in some cases, extensive bone resorption may be present even when there is no radiographic

evidence (8). Cone beam computed tomography (CBCT) is a special type of x-ray equipment used when regular dental or facial x-rays are not sufficient (9). CBCT has the ability to visualize anatomical structures in 3 dimensions with higher resolution, this advantage increases the power of detection(10). In endodontic practice, CBCT imaging with limited field of view (FOV) has been suggested for diagnosis in patients with contradictory or nonspecific clinical signs and symptoms(11). It is important to review radiographic procedures because dentists' knowledge of all the procedures can be important in choosing a method that gives them the most reliable information about bone resorption around the AP. Previous meta-analysis study (12) have been performed in this regard, however, insufficient evidence has been provided in this regard. The present study seeks to examine newer studies over the past decade because with advances in science and technology, changes in radiographs have occurred. Therefore the aim of current study was evaluate accuracy values of Cone-beam Computed Tomographic Imaging and Periapical Radiographs on discrimination of Apical Periodontitis.

#### Method

#### Search strategy

From the electronic databases, PubMed, Scopus, Web of Science, EBSCO, and Embase have been used to perform a systematic literature over the last ten years between 2011 and September 2021. The reason for choosing studies in the last ten years is to be able to provide sufficient evidence in this area and use newer studies. Therefore, a software program (Endnote X8) has been utilized for managing the electronic titles. From the electronic databases, PubMed, Scopus, LILACS, Web of Science, EBSCO, LIVIVO, and Embase have been used to perform a systematic literature over the last ten years between 2011 and September 2021. Effect size with 95% confidence interval, random effect model and REML method were calculated. The Meta analysis have been evaluated with the statistical software Stata/MP v.16 (The fastest version of Stata).

### Searches were performed with mesh terms:

("Radiography, Dental, Digital" [Mesh] AND "Radiography, Dental" [Mesh]) AND ("Radiography, Panoramic/classification"[Mesh] OR "Radiography, Panoramic/methods"[Mesh] OR "Radiography, Panoramic/statistics and numerical data" [Mesh] )) OR "Radiography, Panoramic"[Mesh]) AND "Cone-Beam Computed Tomography"[Mesh]) OR ( "Cone-Beam Computed Tomography/classification"[Mesh] OR "Cone-Beam Computed Tomography/instrumentation"[Mesh] OR "Cone-Beam Computed Tomography/methods"[Mesh] OR "Cone-Beam Computed Tomography/statistics and numerical data" [Mesh] )) AND "Periapical Periodontitis"[Mesh]) OR ( "Periapical Periodontitis/diagnosis"[Mesh] OR "Periapical Periodontitis/diagnostic imaging"[Mesh] )) OR ( "Periapical Diseases/diagnosis"[Mesh] OR "Periapical Diseases/diagnostic imaging"[Mesh] )) OR ( "Periapical Tissue/diagnosis"[Mesh] OR

"Periapical Tissue/diagnostic imaging"[Mesh] )) OR "Dental Implantation, Endosseous, Endodontic"[Mesh]) AND "Data Accuracy/statistics and numerical data"[Mesh]) OR "Data Accuracy"[Mesh]) OR "Sensitivity and Specificity"[Mesh].

This systematic review has been conducted on the basis of the key consideration of the PRISMA Statement–Perfumed Reporting Items for the Systematic Review and Meta-analysis(13), and PECO strategy (Table1).

### Selection criteria

Inclusion criteria: Randomized controlled trials studies, controlled clinical trials; Prospective and retrospective cohort studies, observational study, case control studies, In vitro studies; in human; diagnosis of actual or artificial AP with no lesions; case reports and reviews; studies without control group; ultrasonography were excluded from the study.

PECO strategy	Description
P	Population: Teeth with Apical Periodontitis
E	Exposure: CBCT
С	Comparison: Periapical Radiographs
0	Outcome: diagnostic accuracy value

### Table 1. PECO strategy.

#### Data Extraction and analysis method :

The data were extracted from the research included years, sample size, Index test, Observers. Quality Assessment Tool for Diagnostic Accuracy Studies-2 (QUADAS-2) (14), used to assessed quality of the studies that included in present meta-analysis, Risk of bias was judged as "low", "high" or "unclear".

For Data extraction, two reviewers blind and independently extracted data from abstract and full text of studies that included. Prior to the screening, kappa statistics was carried out in order to verify the agreement level between the reviewers. The kappa values were higher than 0.80.

Effect size with 95% confidence interval (CI), random or fixed effect model and REML and inversevariance method were calculated. Random effects were used to deal with potential heterogeneity and  $I^2$  showed heterogeneity.  $I^2$  values above 50% signified moderate-to-high heterogeneity. The Meta analysis have been evaluated with the statistical software Stata/MP v.16 (The fastest version of Stata).

#### **Results** :

In the initial review of the existing literature and based on keywords related to the subject of the study, first 343 studies were found in databases. After deleting similar and duplicate studies, the abstract of 331 studies was reviewed. At this stage, studies that did not meet the inclusion criteria were excluded from the study (285 studies). The full text of 46 studies was reviewed and 41 studies were excluded, finally five studies were selected. 331 studies were selected to review the abstracts, the full text of 46 studies was reviewed; finally, five studies were selected.

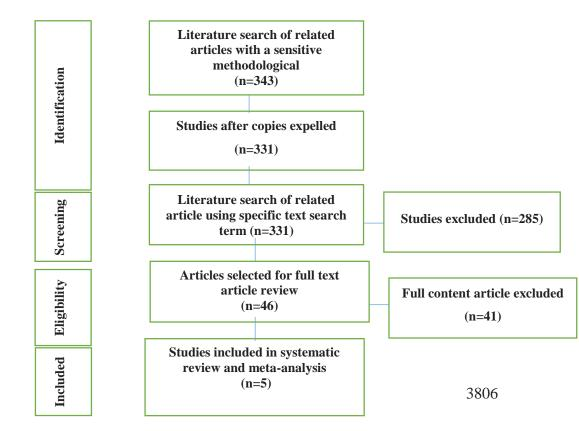

#### Figure 1. Flowchart of the literature search and selection criteria

#### **Characteristics :**

Five studies have been included in present article. The number of teeth a total was 269. Other characteristics of the selected studies are reported in Table 2.

#### Assessing risk of bias :

According to QUADAS-2 tool, all studies for patient selection have a high risk of bias and a low risk of bias for Reference standard and Flow and timing.

Study. Years	Number	Number	er of images	CBCT imaging			Index	
	of teeth	CBCT	Control	voxel	field	Acquisition	pixel	test
	1		ļ	resolution	of	time	resolution	
	1		, I	1	view		,	
Gudac et	176	128	162	84 kV, 5	6×16	18.3 sec	2,560 x	CBCT
al.,2020 (15)	1		, I	mA, 0.3	cm		1,440	DPR
	I		, <u> </u>	mm		·		
Kanagasingam	67	67	67	60 kVp,	50	NR	NR	DPR
et al.,2017	1		, I	2 mA and	mm		,	CBCT
(16)	I		, <u> </u>	10.8 s		·		
Liang et al,	15	63	37	70 kVp,	4×4	17.5 sec	NR	DPR
2014 (17)	1		, l	3–5 ,	cm	1		CBCT
	1		, I	0.125-		1		
	1			mm				
Tsai et al,	6	80	16	80 kVP,	40×40	NR	NR	DPR
2012 (18)	1		ļ	7 mA,	mm	1		CBCT
	1		, I	0.125-			,	
	1			mm				
Lennon et al,	5	10	10	90 kV,	4×4	NR	NR	CBCT
2011 (19)				2 mA	cm		1	

#### Table2. Studies selected for systematic review and meta-analysis.

DPR: Digital Periapical Radiography

Table3. Bias assessment According to QUADAS-2					
Study. Years	Patient	Index test	Reference	Flow and	
	selection		standard	timing	
Gudac et al.,2020 (15)	-	+	+	+	
Kanagasingam et al.,2017 (16)	•	?	+	+	

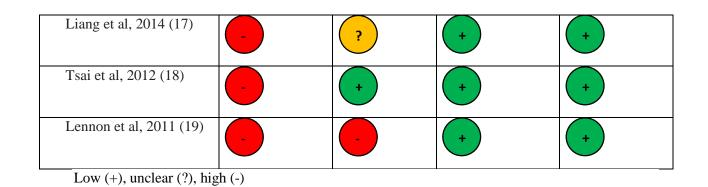

### Sensitivity of CBCT :

Sensitivity of CBCT on discrimination of Apical Periodontitis was 92% (ES 92%; 95% CI 78%, 100%) among five studies with low heterogeneity ( $I^2 < 0\%$ ; P =0.99) (Figure 2).

Sensitivity of CBCT Study		Sensitivity with 95% CI	Weight (%)
Gudac et al.,2020		0.92 [ 0.57, 1.27]	17.16
Kanagasingam et al.,2017		0.89 [ 0.60, 1.18]	24.71
Liang et al, 2014		- 1.00 [ 0.69, 1.31]	21.72
Tsai et al, 2012		0.90 [ 0.55, 1.25]	17.16
Lennon et al, 2011	<b>_</b>	0.91 [ 0.58, 1.24]	19.24
<b>Overall</b> Heterogeneity: $τ^2 = 0.00$ , $I^2 = 0.00\%$ , $H^2 = 1.00$ Test of $θ_i = θ_j$ : Q(4) = 0.30, p = 0.99		0.92 [ 0.78, 1.07]	
	.6 .8 1 1.2	1.4	

Random-effects REML model

### Figure2. Forest plot showed Sensitivity of CBCT on discrimination of Apical Periodontitis

### Specificity of CBCT :

Specificity of CBCT on discrimination of Apical Periodontitis was 92% (ES, 92%; 95% CI 77%, 100%) among five studies with low heterogeneity ( $I^2 = 0\%$ ; P =0.69) (Figure 3).

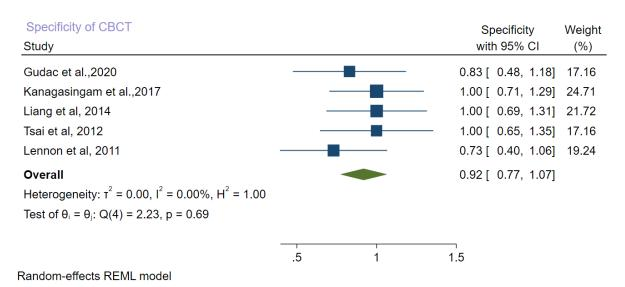

Figure 3. Forest plot showed Specificity of CBCT on discrimination of Apical Periodontitis

### Sensitivity of DPR :

Sensitivity of DPR on discrimination of Apical Periodontitis was 50% (ES, 50%; 95% CI 33%, 67%) among five studies with low heterogeneity ( $I^2 = 29.47\%$ ; P =0.24) (Figure 4).

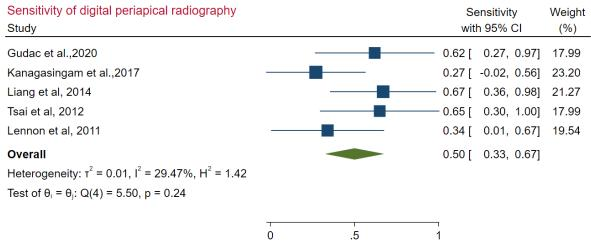

Random-effects REML model

Figure 4. Forest plot showed Sensitivity of DPR on discrimination of Apical Periodontitis

### Specificity of DPR :

Specificity of DPR on discrimination of Apical Periodontitis was 91% (ES, 91%; 95% CI 77%, 100%) among five studies with low heterogeneity ( $I^2 = 0\%$ ; P =0.81) (Figure 5).

Specificity of digital periapical radiography Study		Specificity with 95% Cl	Weight (%)
Gudac et al.,2020	<b>_</b>	0.73 [ 0.38, 1.08]	17.16
Kanagasingam et al.,2017		0.99 [ 0.70, 1.28]	24.71
Liang et al, 2014		1.00 [ 0.69, 1.31]	21.72
Tsai et al, 2012		0.89 [ 0.54, 1.24]	17.16
Lennon et al, 2011		0.91 [ 0.58, 1.24]	19.24
<b>Overall</b> Heterogeneity: $\tau^2 = 0.00$ , $I^2 = 0.00\%$ , $H^2 = 1.00$ Test of $\theta_i = \theta_j$ : Q(4) = 1.61, p = 0.81		0.91[ 0.77, 1.06]	
	.5 1	1.5	

Random-effects REML model

Figure 4. Forest plot showed Specificity of DPR on discrimination of Apical Periodontitis

#### **Discussion :**

The aim of current systematic review and meta-analysis study was evaluate accuracy values of Conebeam Computed Tomographic Imaging and Periapical Radiographs on discrimination of Apical Periodontitis. Sensitivity and specificity values for DPR and CBCT varied from study to study, however, low heterogeneity was observed between study results. The difference in values could be related to the variation in the size of the bone lesions, the anatomical area under study. In almost all studies on agreement between observers, little information was reported. Regarding the anatomic region examined in each study, lesions in cortical bone were detected with greater accuracy than in trabecular bone(20). In matching to the common belief that CBCT is able to detect significantly more periapical lesions (21), data showed differences between two radiographic examination methods with regard to the lesion presence. Studies have shown that diagnostic accuracy is more pronounced in larger lesions regardless of the type of radiographic system used(22). Studies have shown that the DOR values of the reported index tests indicate that CBCT imaging had better discriminant test performance (23-25). In a clinical setting, it is important for specialists to know which of the diagnostic radiographic methods is more effective in diagnosing patients than healthy ones; however, all of these radiographic examinations can only detect the presence or absence of bone resorption(26, 27). In the present study, meta-analysis reported the best results of diagnostic accuracy when using CBCT imaging. If CBCT imaging is chosen to diagnose AP, FOV adjustment should be considered to use the lowest possible radiation dose in the patient(28, 29). Given the fact that the CBCT technique provides high radiation doses for the patients, the DPR imaging should be the first choice radiography method as an adjunct to clinical acumen in decision-making process before the endodontic treatment. Only in selected cases, when the character of detectable pathology

is questioned by DPR and by clinical tests, additional radiographic examination using CBCT should be considered. These assumptions are in agreement with the position statement of the European Society of Endodontology on the use of CBCT in endodontics (30). The main methodological limitation of current systematic review and meta-analysis was that all included studies used in vitro methods in which artificial AP were induced in the skeletal material by drilled holes or acid applied at the periapical bone tissue.

#### **Conclusion :**

Current study reported Cone-beam Computed Tomographic Imaging has better diagnostic accuracy (Sensitivity and Specificity) on discrimination of Apical Periodontitis than Periapical Radiographs, in general it can be said that Cone-beam Computed Tomographic imaging reports values with excellent accuracy.

#### **References :**

- 1. Graunaite I, Lodiene G, Maciulskiene V. Pathogenesis of apical periodontitis: a literature review. Journal of oral & maxillofacial research. 2011;2(4).
- Kubono Y, Mayahara M, Otsuka H, Kataoka R, Takagi Y, Asari J, et al. Analysis of periapical alveolar bone resorption after the removal of interdental wire ligation. Pediatric Dental Journal. 2015;25(1):1-7.
- Zhang X, Li Y, Ge Z, Zhao H, Miao L, Pan Y. The dimension and morphology of alveolar bone at maxillary anterior teeth in periodontitis: a retrospective analysis—using CBCT. Int J Oral Sci. 2020;12(1):1-9.
- 4. Musu D, Bardini G, Shemesh H, Dettori C, Cotti E. Multimodular assessment of a traumatic bone cyst overlapped with apical periodontitis. Case Reports in Dentistry. 2020;2020.
- 5. Mostafapoor M, Hemmatian S. Evaluation of the accuracy values of cone-beam CT regarding apical periodontitis: a systematic review and meta-analysis. Oral Radiology. 2021:1-6.
- 6. Antony DP, Thomas T, Nivedhitha M. Two-dimensional periapical, panoramic radiography versus three-dimensional cone-beam computed tomography in the detection of periapical lesion after endodontic treatment: A systematic review. Cureus. 2020;12(4).
- 7. Chang L, Umorin M, Augsburger RA, Glickman GN, Jalali P. Periradicular lesions in cancellous bone can be detected radiographically. Journal of endodontics. 2020;46(4):496-501.
- 8. Bender I, Seltzer S. Roentgenographic and direct observation of experimental lesions in bone: I. The Journal of the American Dental Association. 1961;62(2):152-60.
- Gaêta-Araujo H, Alzoubi T, Vasconcelos KdF, Orhan K, Pauwels R, Casselman JW, et al. Cone beam computed tomography in dentomaxillofacial radiology: a two-decade overview. Dentomaxillofacial Radiology. 2020;49(8):20200145.

- 10.Patel S, Brown J, Pimentel T, Kelly R, Abella F, Durack C. Cone beam computed tomography in endodontics–a review of the literature. International endodontic journal. 2019;52(8):1138-52.
- 11. White SC, Heslop EW, Hollender LG, Mosier KM, Ruprecht A, Shrout MK. Parameters of radiologic care: An official report of the American Academy of Oral and Maxillofacial Radiology. Oral Surgery, Oral Medicine, Oral Pathology, Oral Radiology, and Endodontology. 2001;91(5):498-511.
- 12. Dutra KL, Haas L, Porporatti AL, Flores-Mir C, Santos JN, Mezzomo LA, et al. Diagnostic accuracy of cone-beam computed tomography and conventional radiography on apical periodontitis: a systematic review and meta-analysis. Journal of endodontics. 2016;42(3):356-64.
- 13.Moher D, Liberati A, Tetzlaff J, Altman DG, Altman D, Antes G, et al. Preferred reporting items for systematic reviews and meta-analyses: the PRISMA statement (Chinese edition). Journal of Chinese Integrative Medicine. 2009;7(9):889-96.
- 14. Whiting PF, Rutjes AW, Westwood ME, Mallett S, Deeks JJ, Reitsma JB, et al. QUADAS-2: a revised tool for the quality assessment of diagnostic accuracy studies. Annals of internal medicine. 2011;155(8):529-36.
- 15.Gudac J, Hellén-Halme K, Venskutonis T, Puisys A, Machiulskiene V. Comparison of selected anatomical and treatment-related diagnostic parameters estimated by cone-beam computed tomography and digital periapical radiography in teeth with apical periodontitis. Journal of Oral & Maxillofacial Research. 2020;11(2).
- 16.Kanagasingam S, Lim C, Yong C, Mannocci F, Patel S. Diagnostic accuracy of periapical radiography and cone beam computed tomography in detecting apical periodontitis using histopathological findings as a reference standard. International endodontic journal. 2017;50(5):417-26.
- 17.Liang YH, Jiang L, Gao XJ, Shemesh H, Wesselink PR, Wu MK. Detection and measurement of artificial periapical lesions by cone-beam computed tomography. International endodontic journal. 2014;47(4):332-8.
- Tsai P, Torabinejad M, Rice D, Azevedo B. Accuracy of cone-beam computed tomography and periapical radiography in detecting small periapical lesions. Journal of endodontics. 2012;38(7):965-70.
- 19.Lennon S, Patel S, Foschi F, Wilson R, Davies J, Mannocci F. Diagnostic accuracy of limited-volume cone-beam computed tomography in the detection of periapical bone loss: 360° scans versus 180° scans. International endodontic journal. 2011;44(12):1118-27.
- 20. Patel S, Dawood A, Mannocci F, Wilson R, Pitt Ford T. Detection of periapical bone defects in human jaws using cone beam computed tomography and intraoral radiography. International endodontic journal. 2009;42(6):507-15.

- 21.Parker JM, Mol A, Rivera EM, Tawil PZ. Cone-beam computed tomography uses in clinical endodontics: observer variability in detecting periapical lesions. Journal of endodontics. 2017;43(2):184-7.
- 22.Sullivan Jr JE, Di Fiore PM, Koerber A. Radiovisiography in the detection of periapical lesions. Journal of endodontics. 2000;26(1):32-5.
- 23.Restrepo-Restrepo F, Cañas-Jiménez S, Romero-Albarracín R, Villa-Machado P, Pérez-Cano M, Tobón-Arroyave S. Prognosis of root canal treatment in teeth with preoperative apical periodontitis: a study with cone-beam computed tomography and digital periapical radiography. International endodontic journal. 2019;52(11):1533-46.
- 24.Campello AF, Gonçalves LS, Guedes FR, Marques FV. Cone-beam computed tomography versus digital periapical radiography in the detection of artificially created periapical lesions: A pilot study of the diagnostic accuracy of endodontists using both techniques. Imaging Science in Dentistry. 2017;47(1):25-31.
- 25.Khanna AB. Applications of cone beam computed tomography in endodontics. Evidence-Based Endodontics. 2020;5(1):1-16.
- 26.Petersson A, Axelsson S, Davidson T, Frisk F, Hakeberg M, Kvist T, et al. Radiological diagnosis of periapical bone tissue lesions in endodontics: a systematic review. International Endodontic Journal. 2012;45(9):783-801.
- 27.Berlin-Broner Y, Levin L. Dental Implant Success and Endodontic Condition of Adjacent Teeth: A Systematic Review. International Journal of Oral & Maxillofacial Implants. 2020;35(6).
- 28.Last JM. Critical Appraisal. A Dictionary of Epidemiology. 2nd ed. New York: Oxford University Press; 1988.
- 29. Venskutonis T, Plotino G, Juodzbalys G, Mickevičienė L. The importance of cone-beam computed tomography in the management of endodontic problems: a review of the literature. Journal of endodontics. 2014;40(12):1895-901.
- 30.Patel S, Brown J, Semper M, Abella F, Mannocci F. European Society of Endodontology position statement: Use of cone beam computed tomography in Endodontics: European Society of Endodontology (ESE) developed by. International endodontic journal. 2019;52(12):1675-8.